REVIEW OF REPRODUCTIVE SYSTEM

Sp95

MALE

testis
epididymus
vas deferens
ejaculatory duct
urogenital duct
urogenital orifice
accessory glands
 seminal vesicle
 prostate gland
 Cowper's gland
scrotum
corpus tissue
glans penis
prepuce



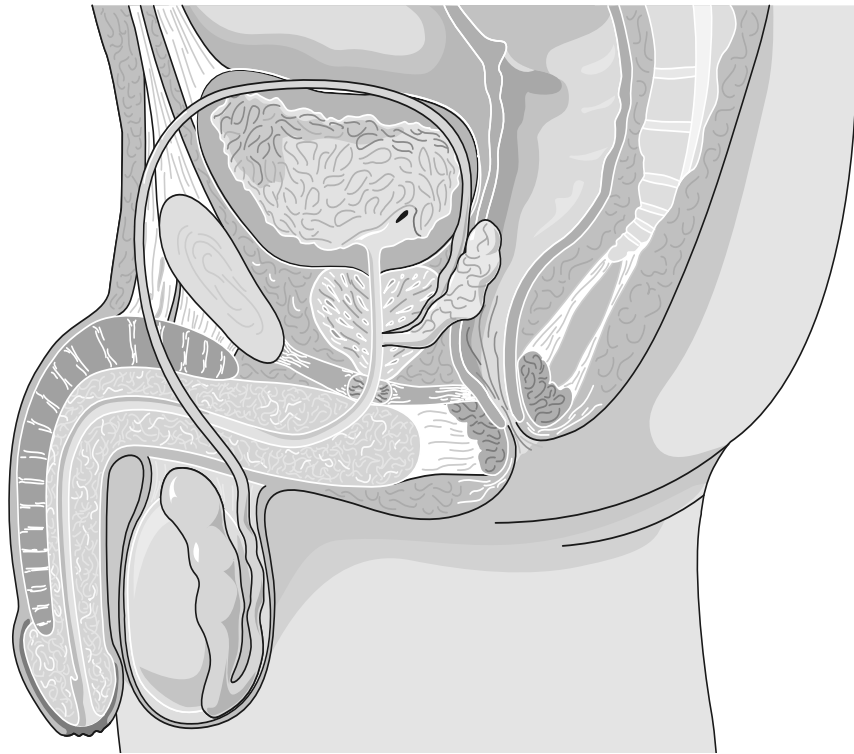

FEMALE

ovary
Fallopian tube (oviduct)
uterus
 endometrium
 myometrium
 cervix
vagina
vaginal orifice
vulva
labia majora
labia minora
mons veneris (mons pubis)
clitoris

