

REVIEW OF RESPIRATORY SYSTEM

Sp95

RESPIRATORY ORGANS

nasal cavity

pharynx

larynx

glottis

epiglottis

Adam's apple

vocal cords

trachea

cartilage

lungs

pulmonary cavities

lobes (3 right & 2 left)

lobules

right & left bronchi

bronchioles

alveoli

diaphragm



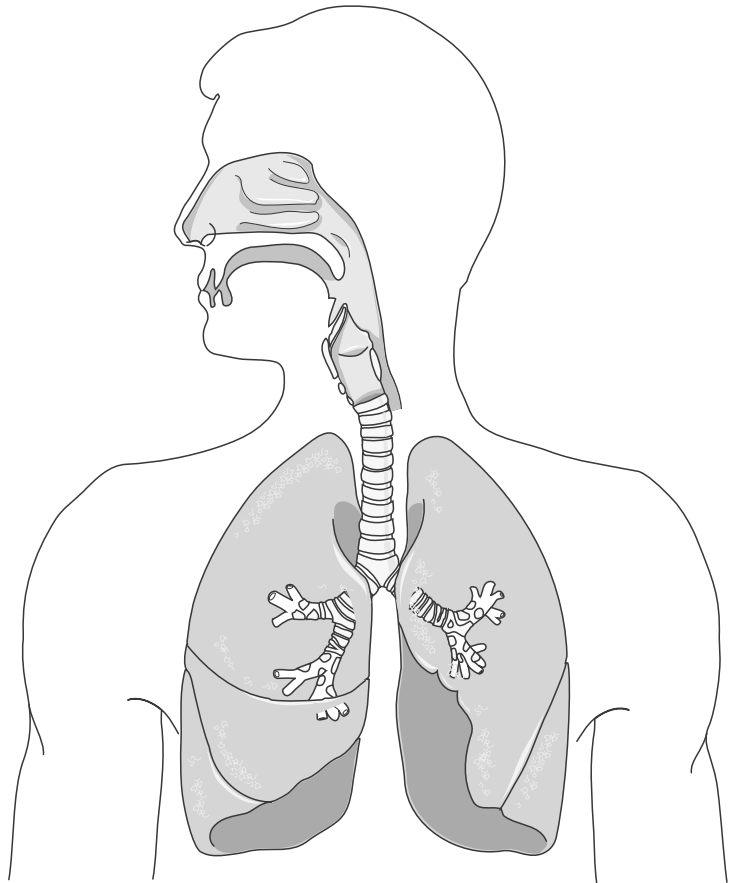

VENTILATION

INSPIRATION



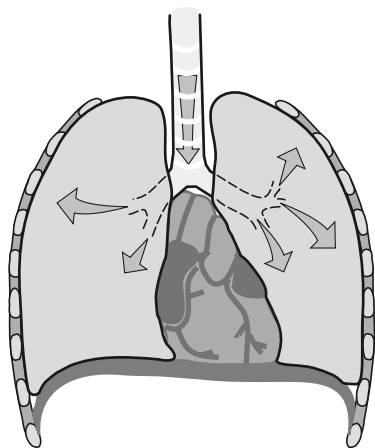

EXPIRATION

