REVIEW OF SENSE ORGANS

Sp95

EYE

conjunctiva
eye muscles
optic nerve
outer layer
 cornea
 sclera
middle layer
 pupil
 iris
 lens
 choroid
inner layer
 retina
 rods & cones
 fovea centralis
 blind spot (optic disc)



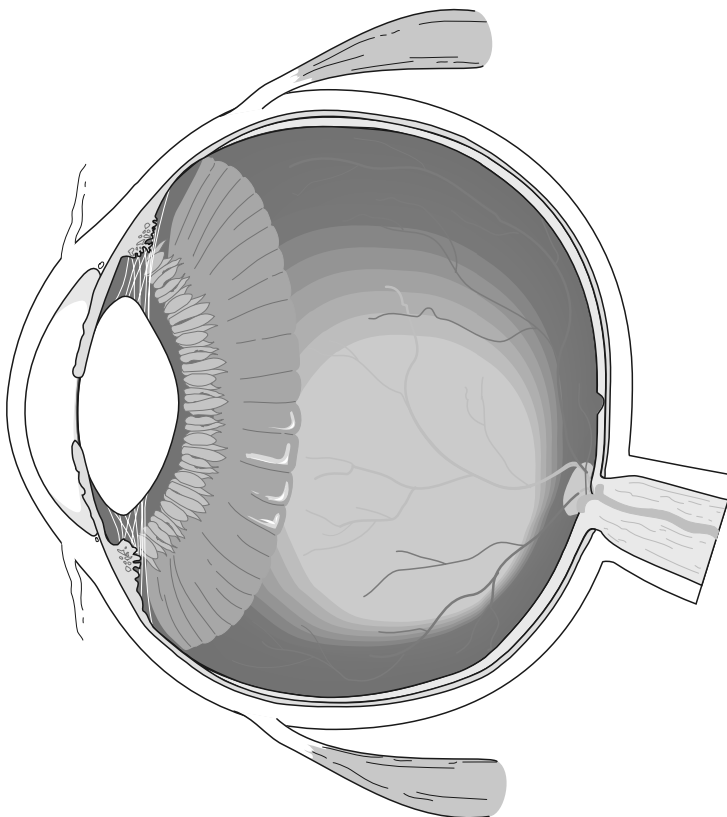

EAR

outer ear
 pinna
 external auditory canal
middle ear
 eardrum
 malleus, incus, stapes
 eustachian tube
inner ear
 vestibule
 semicircular canals
 cochlea

