

Reproductive System

- Gonads
- Tubular systems
- External genitalia

Male Reproductive System

- Testis
- Tubular system
- External genitalia

Male Reproductive System

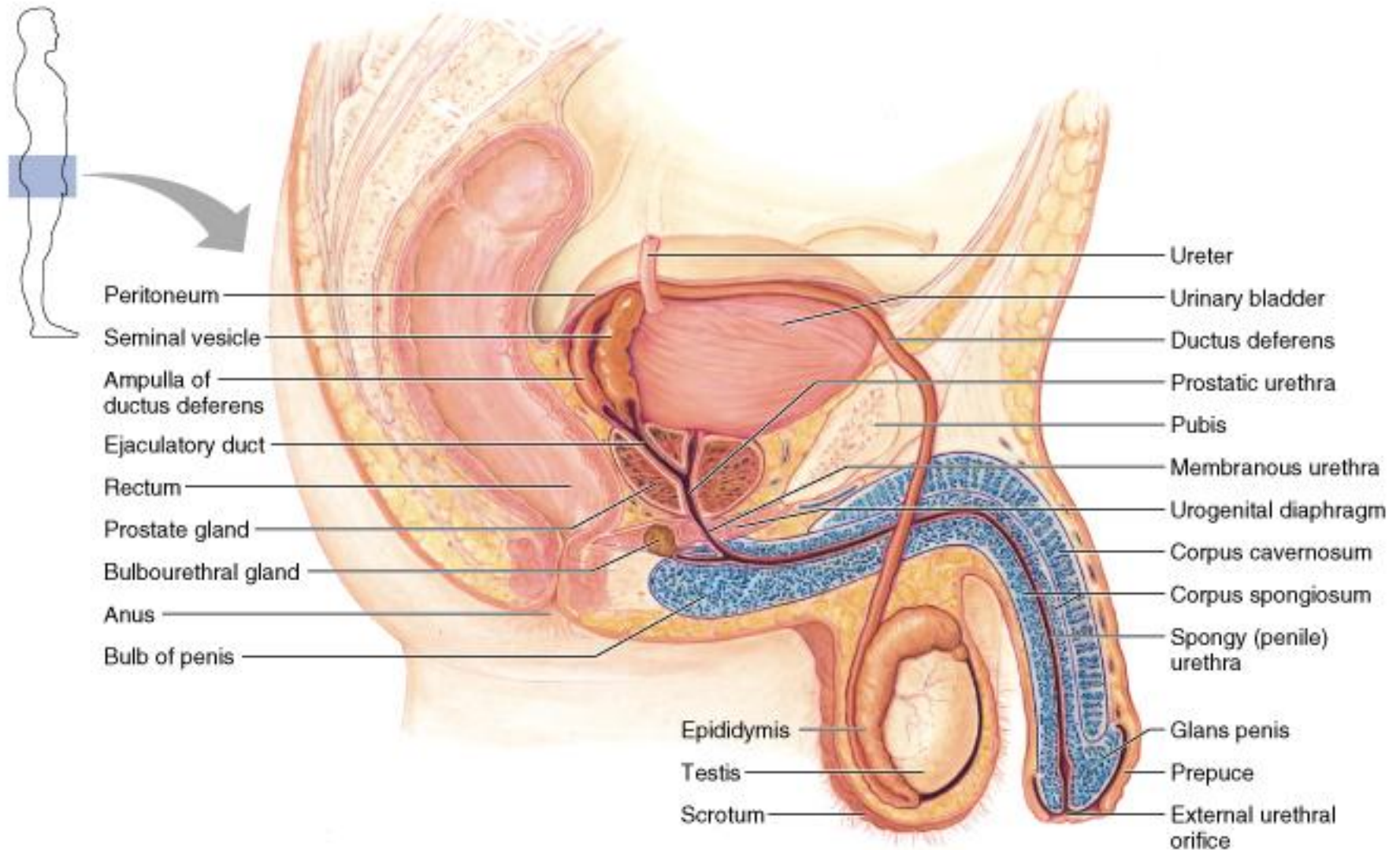

Testis

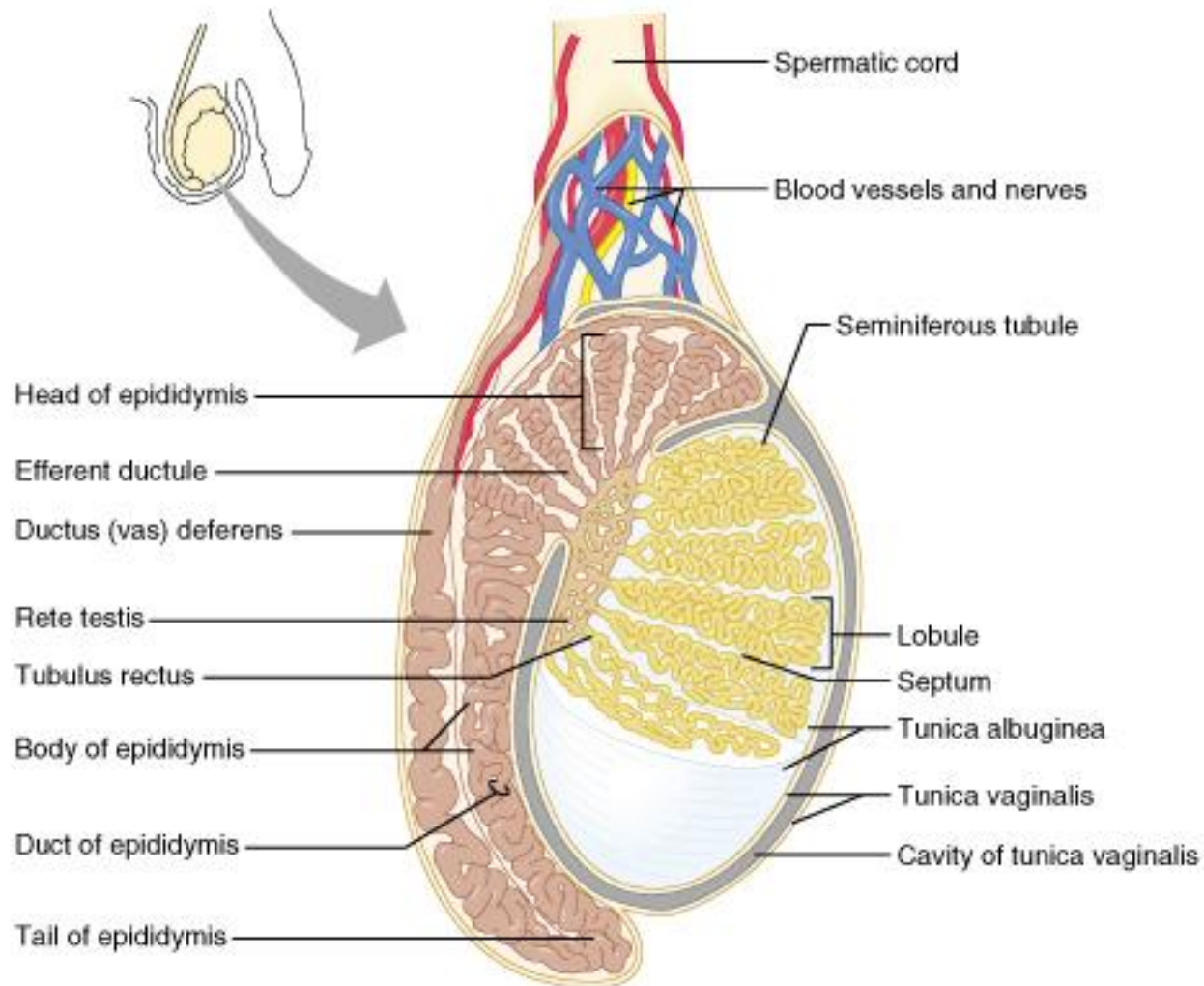

(a)

Testis



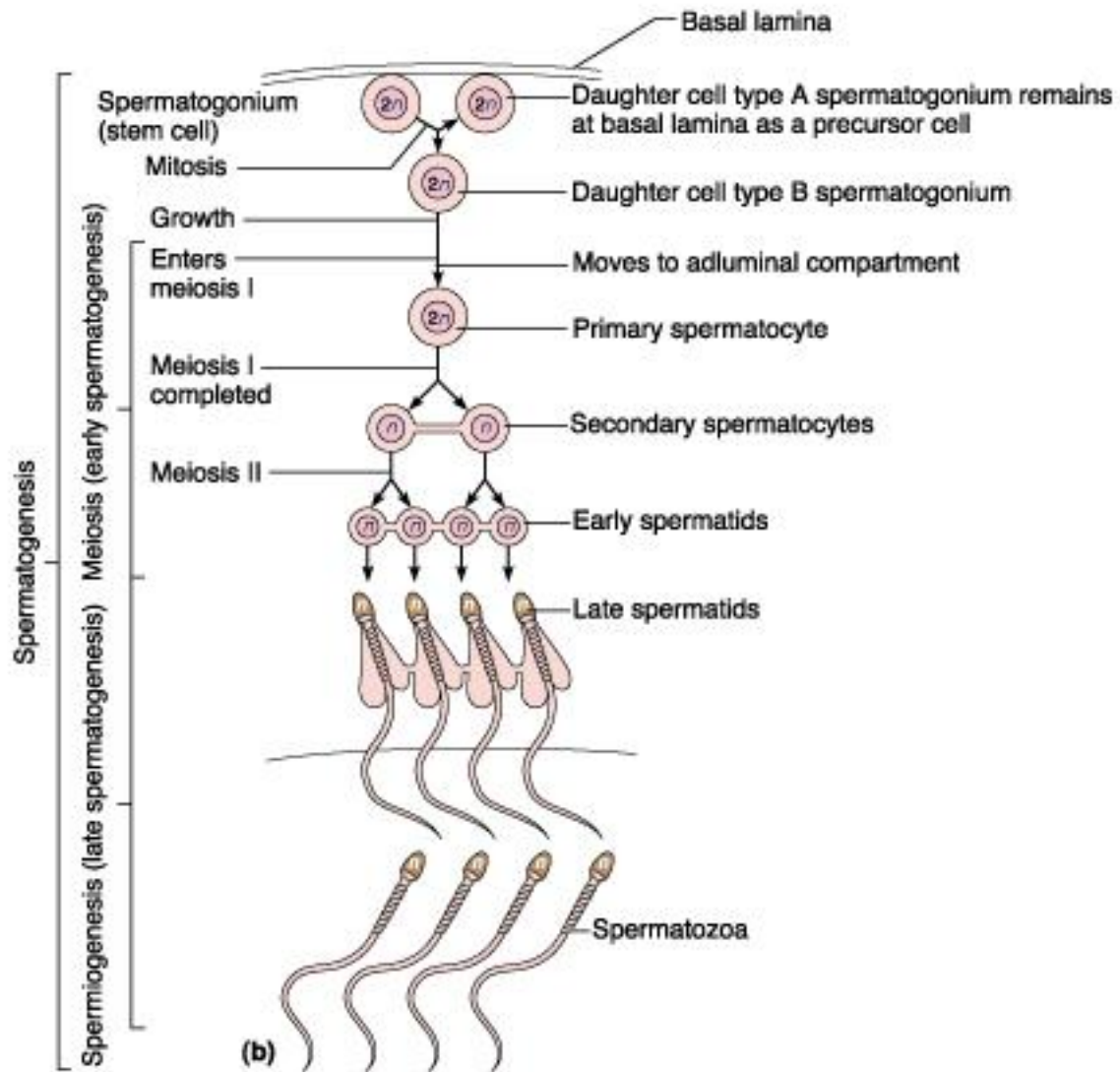

Testis



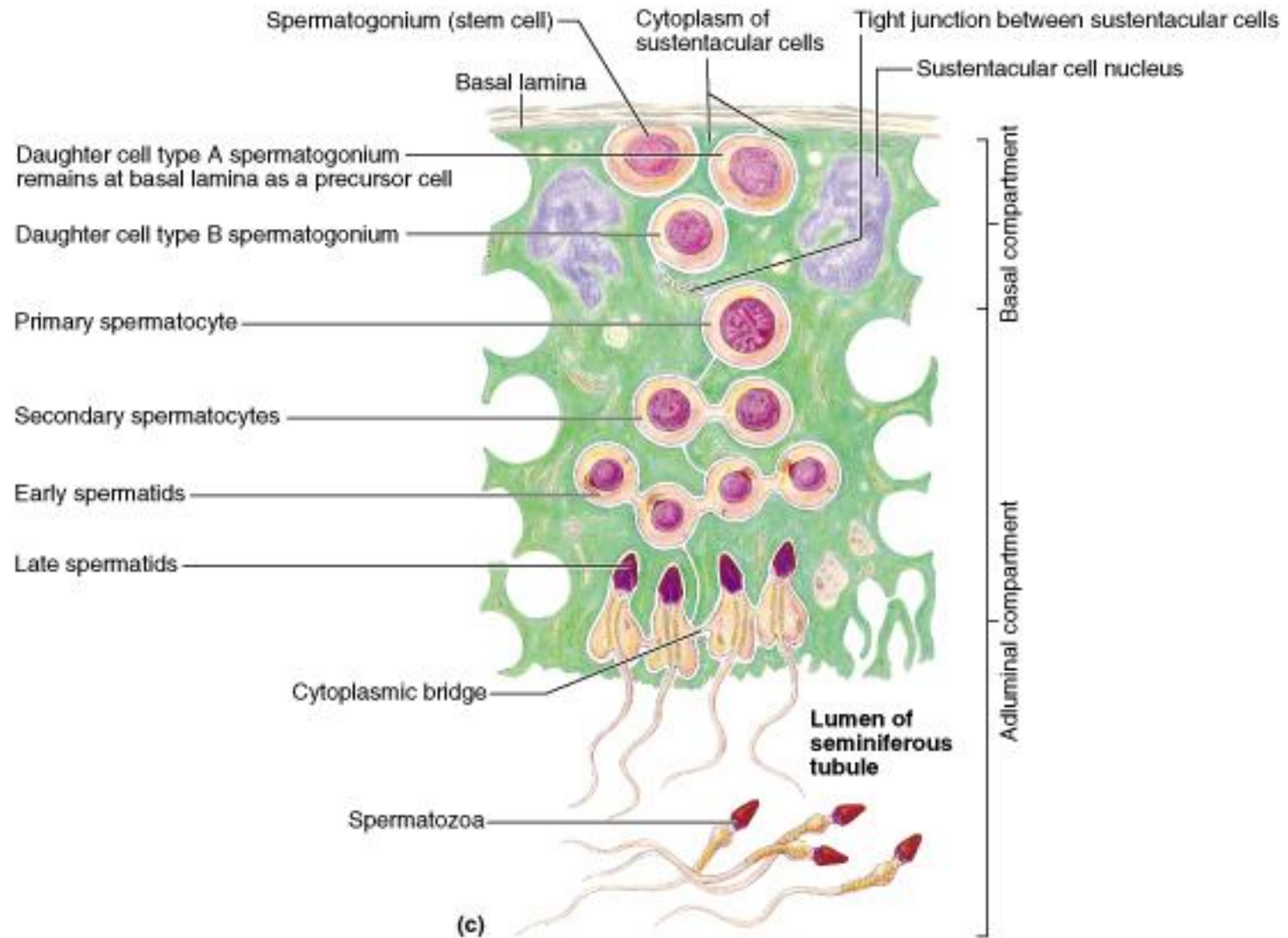

Testis



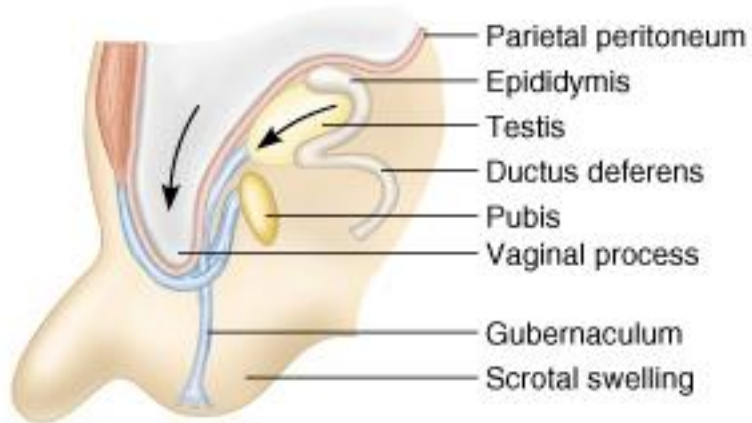

(a)

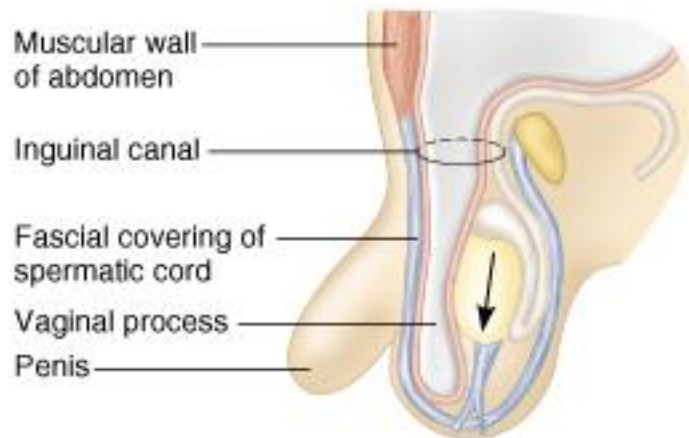

(b)

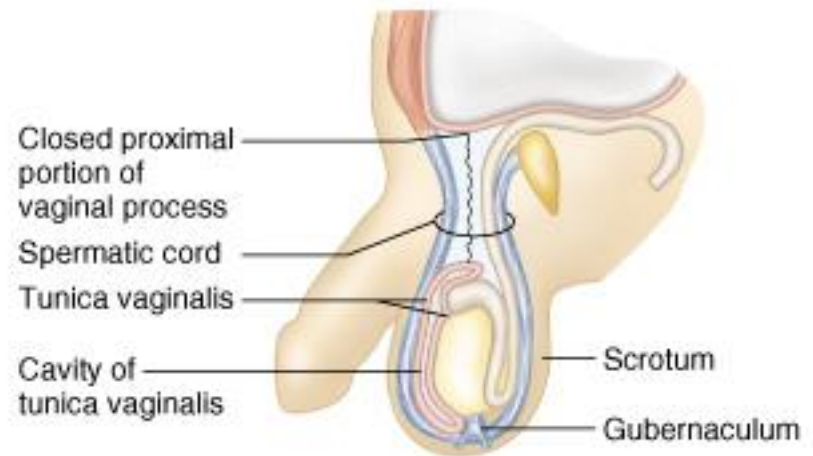

(c)

Testis



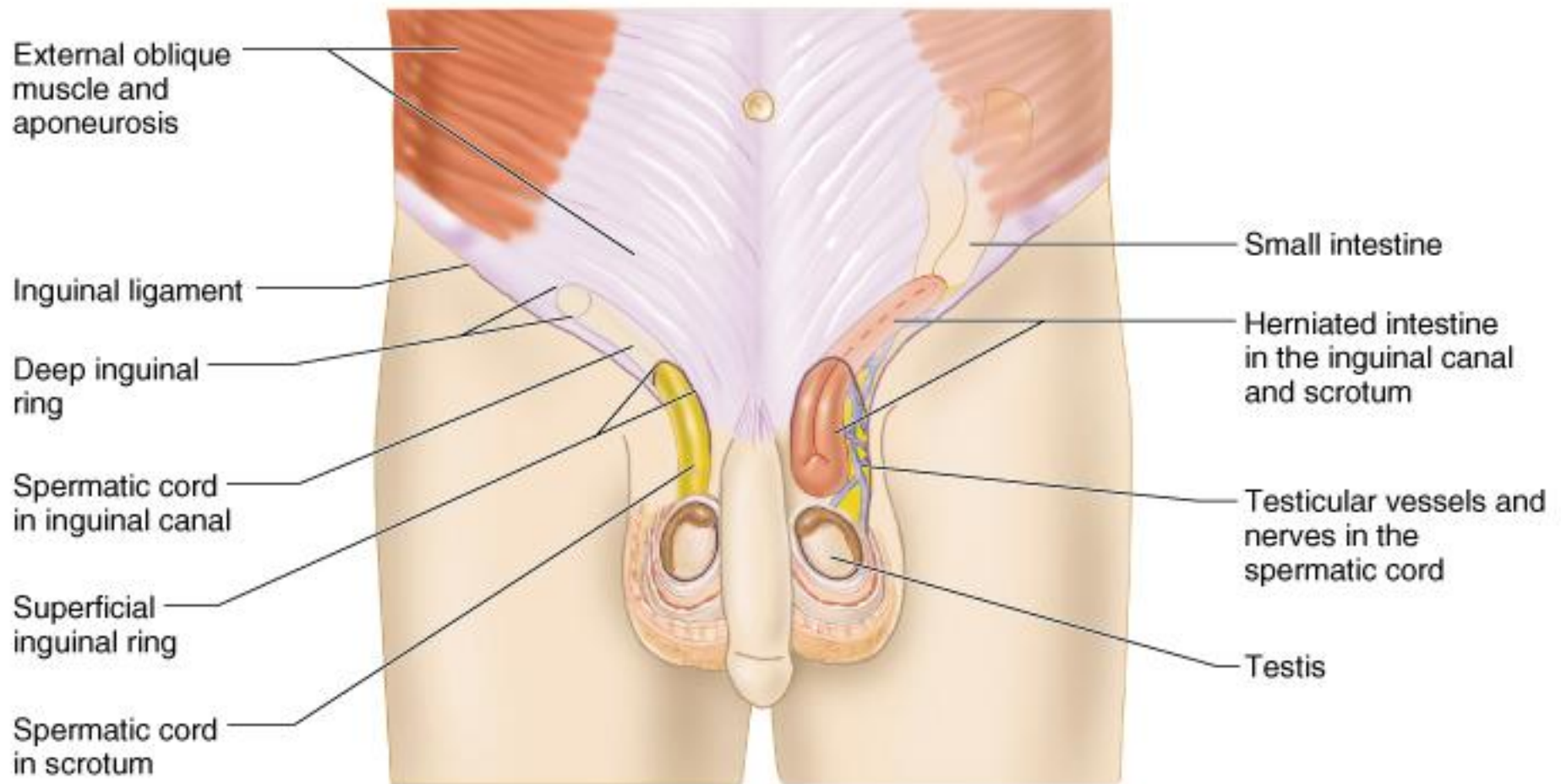

Testis



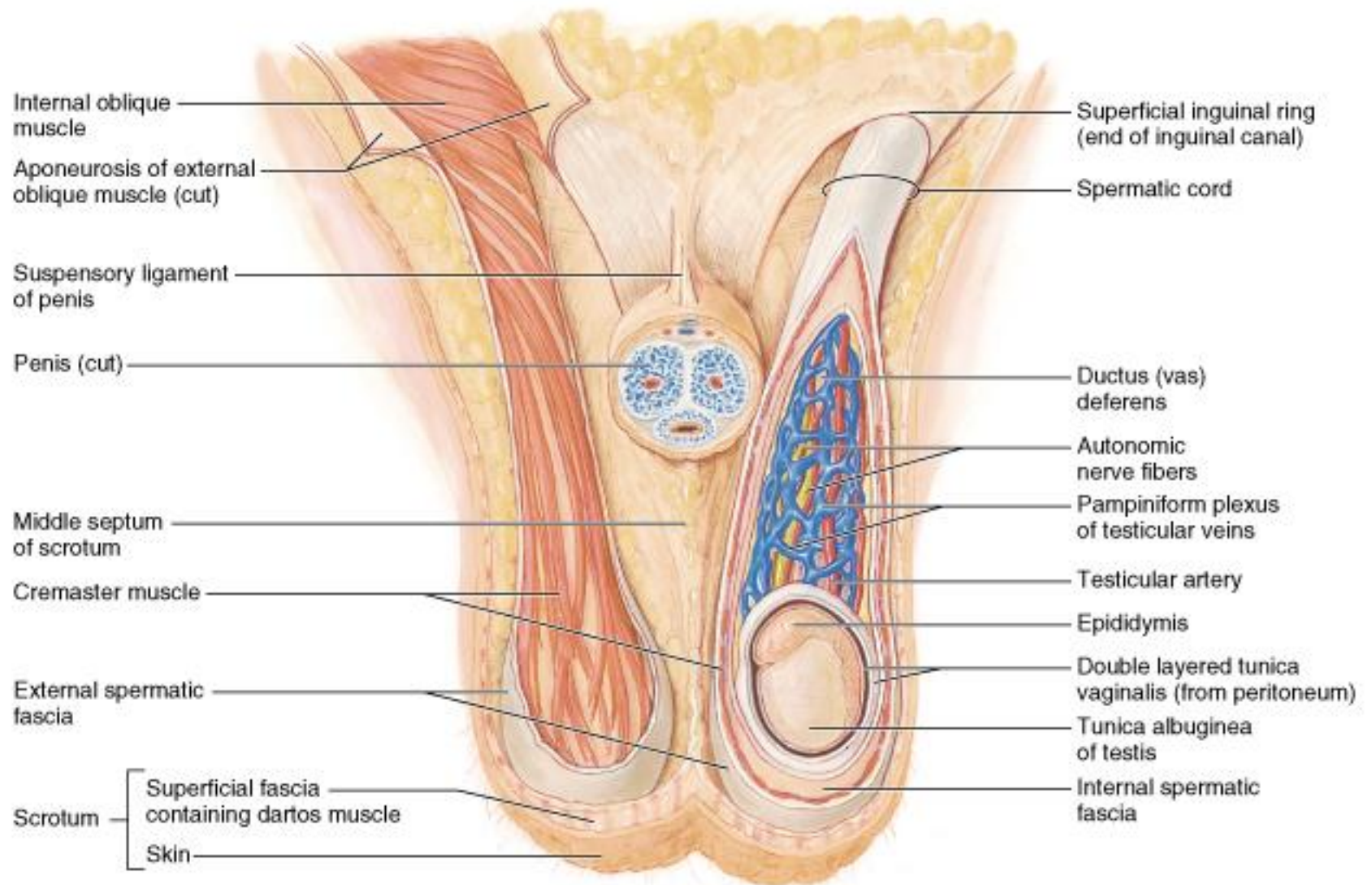

Tubular System



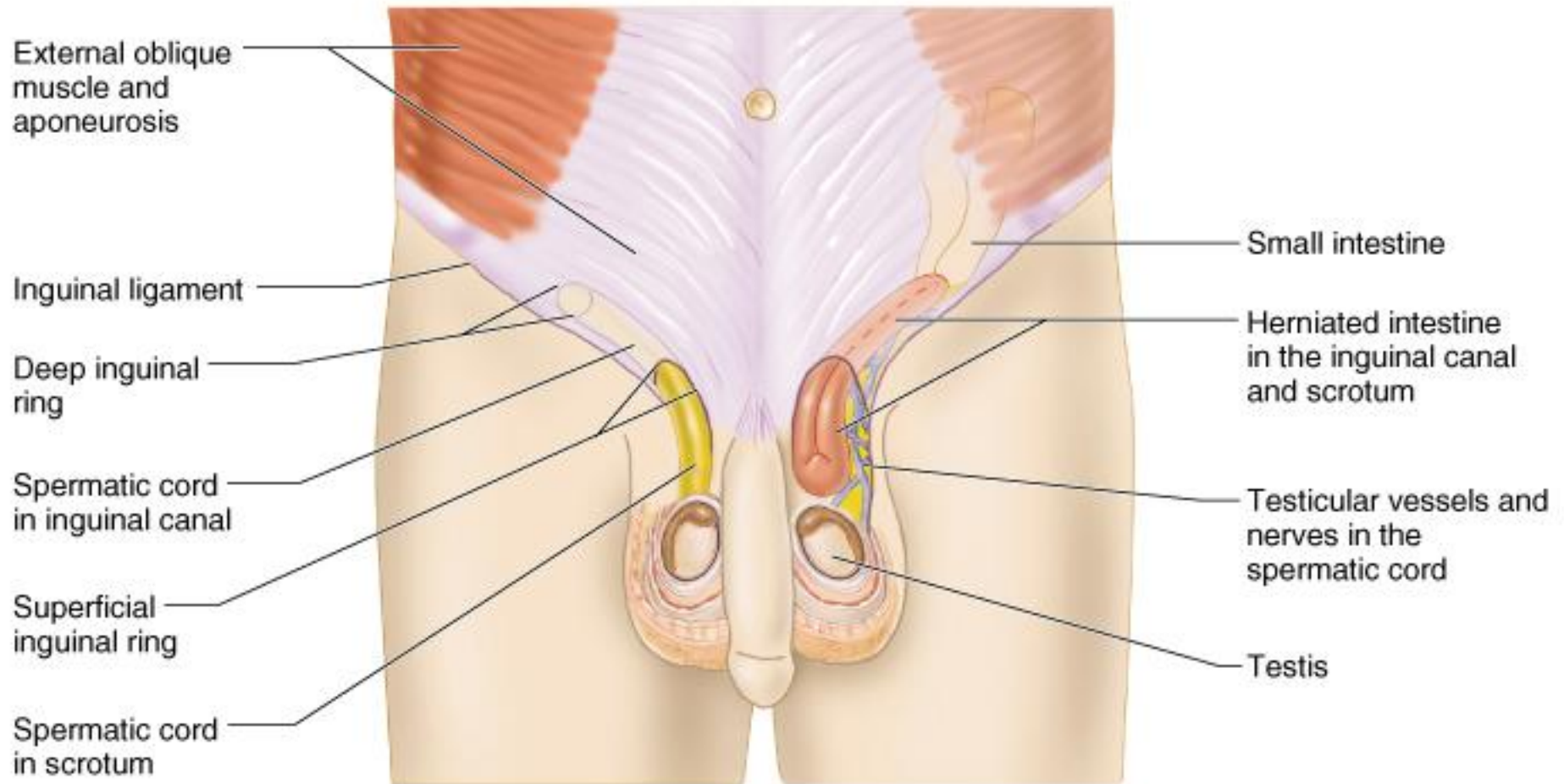

Tubular System



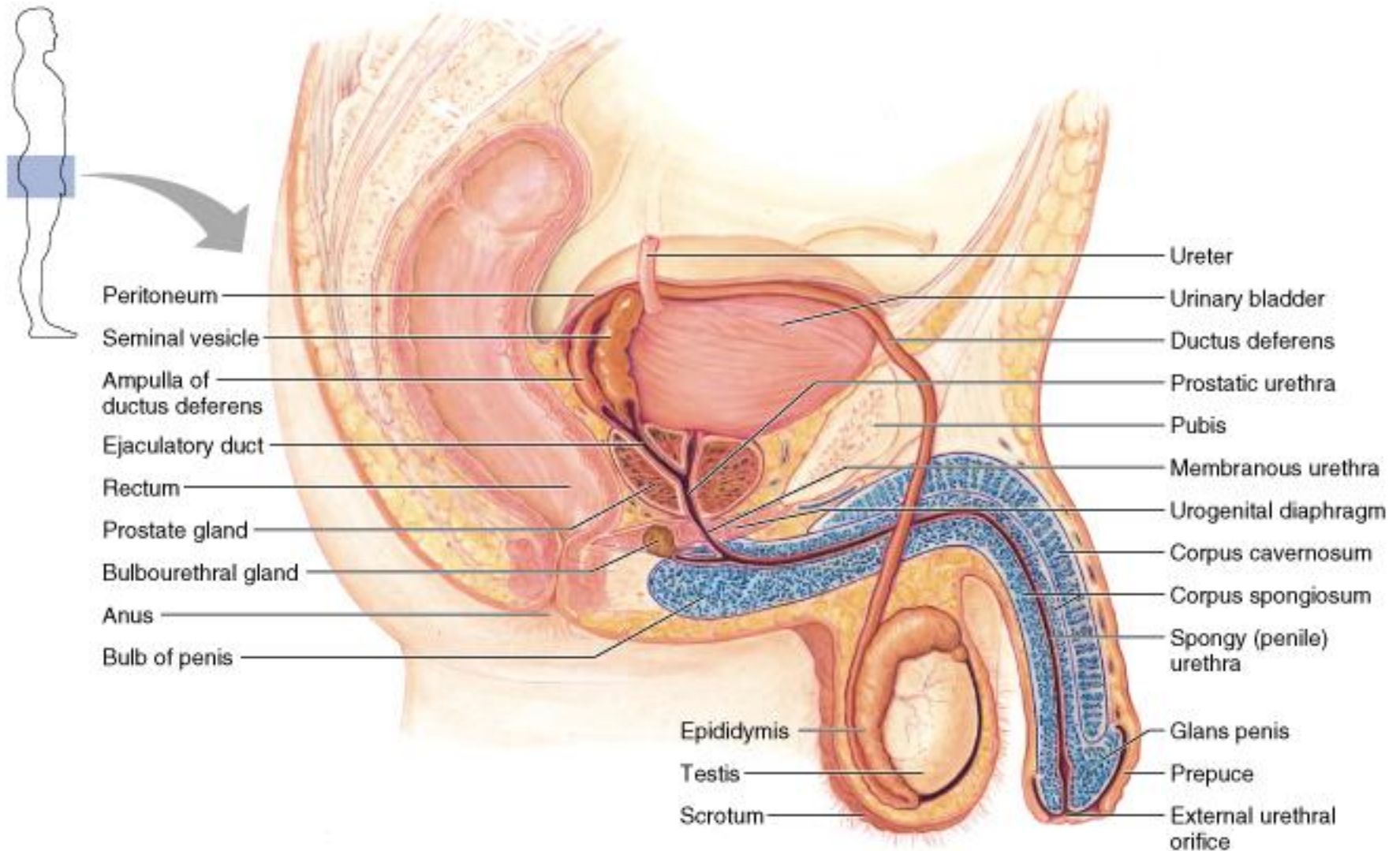

Tubular System



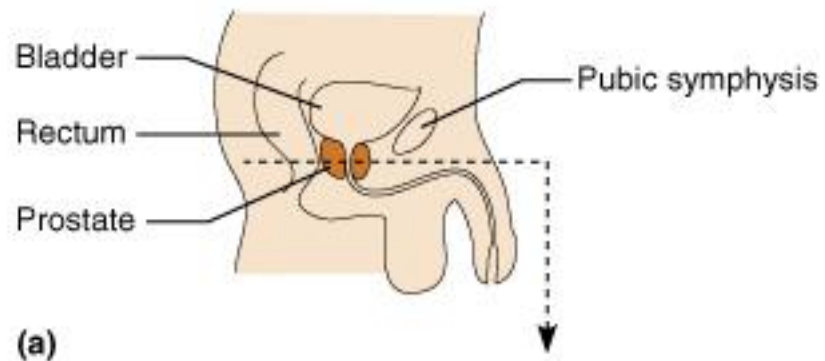

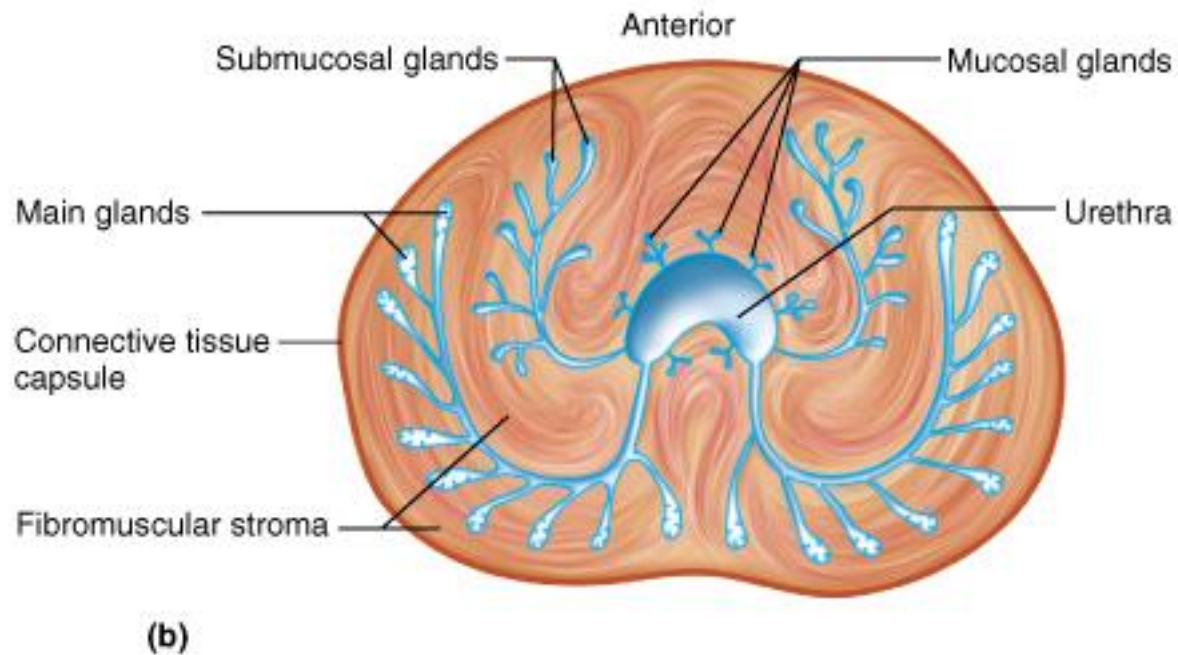

Tubular System



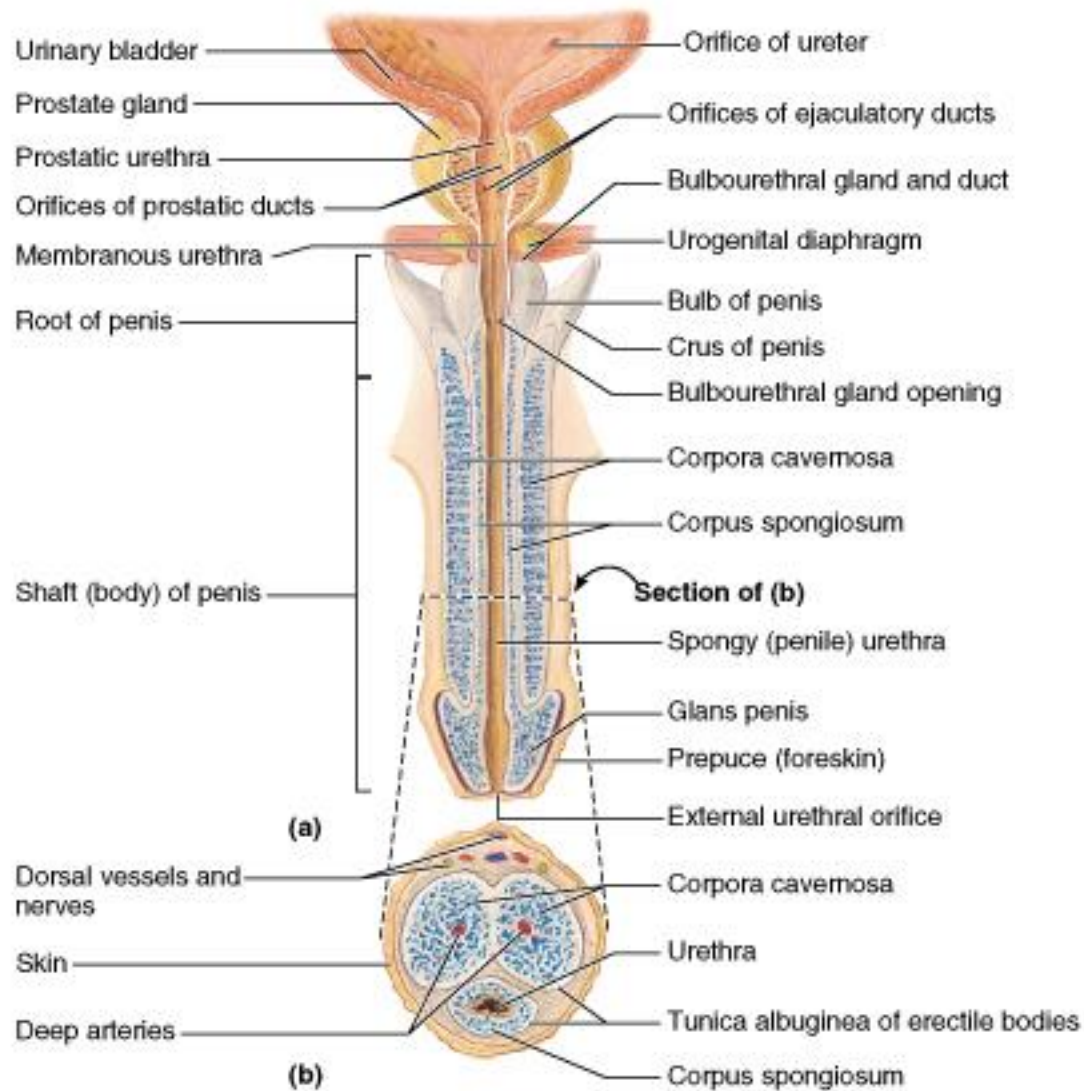

External Genitalia



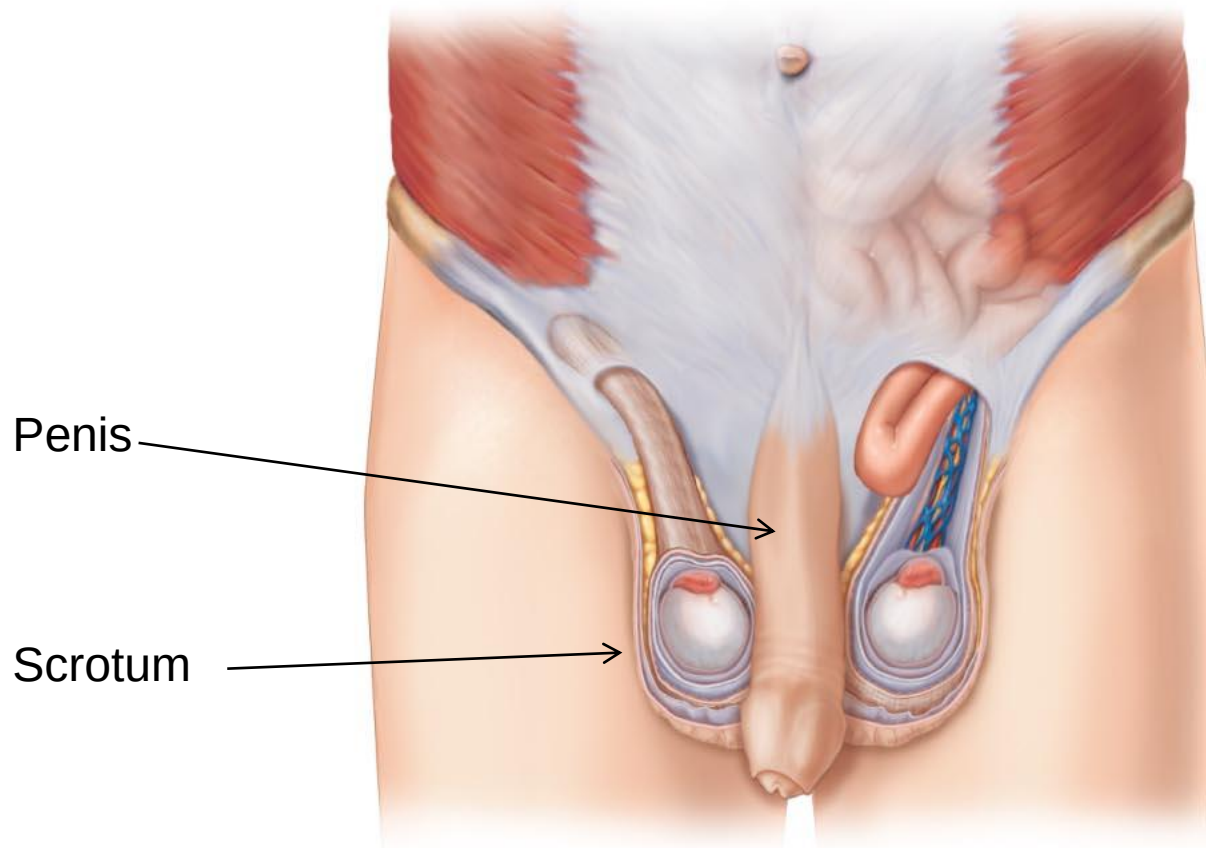

External Genitalia - Scrotum

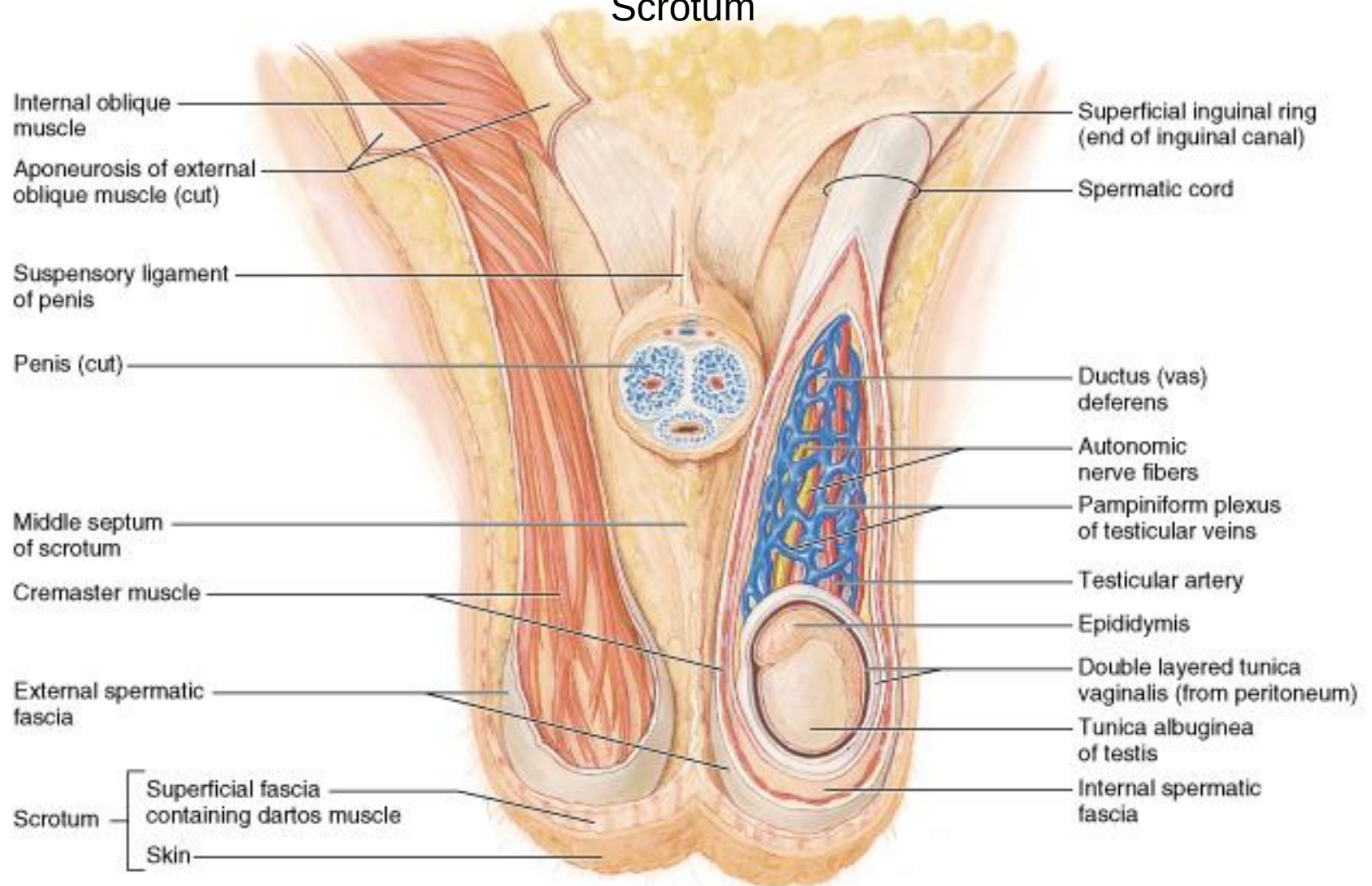

External Genitalia – Penis

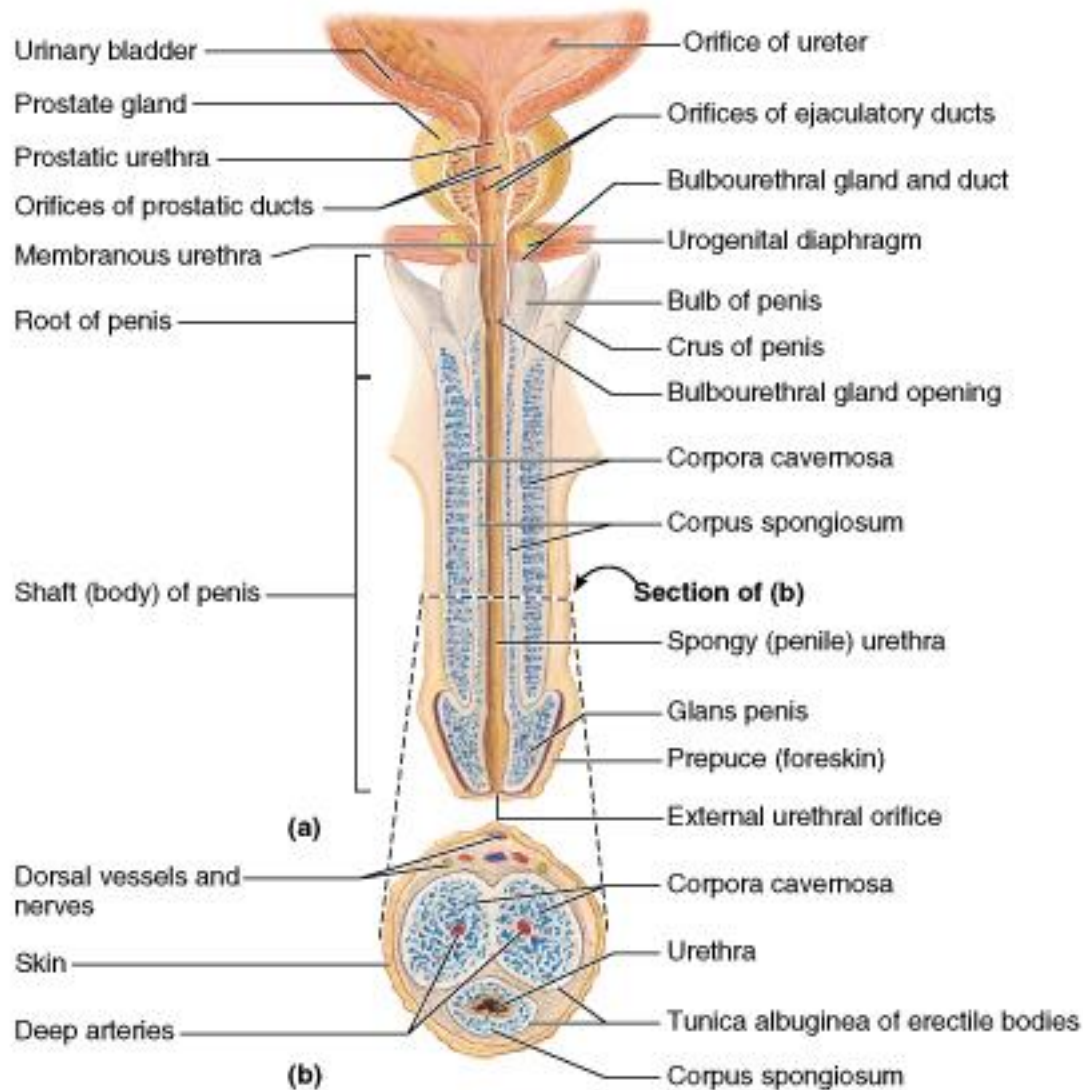

Female Reproductive System

- Ovary
- Tubular system
- External genitalia

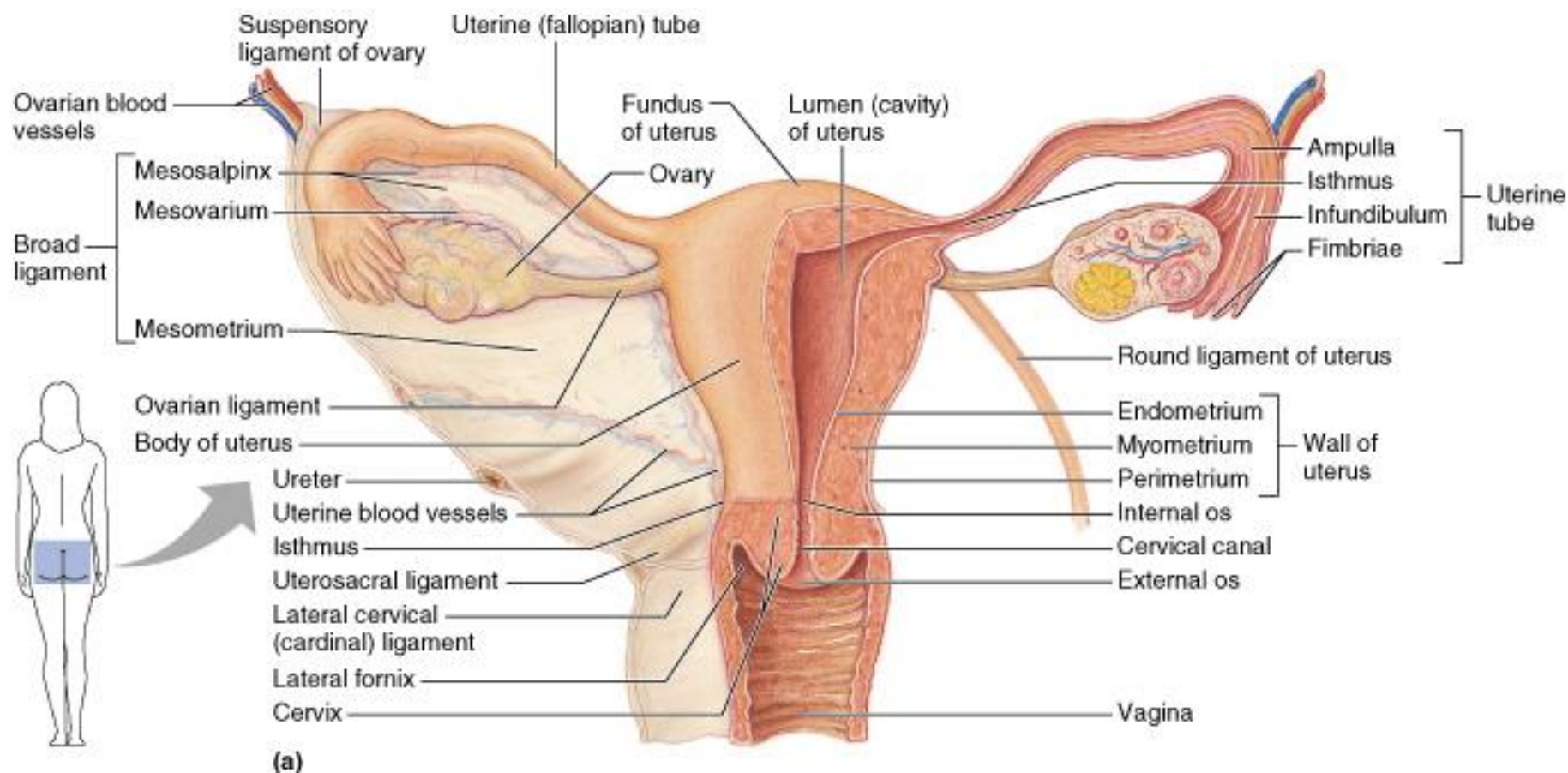

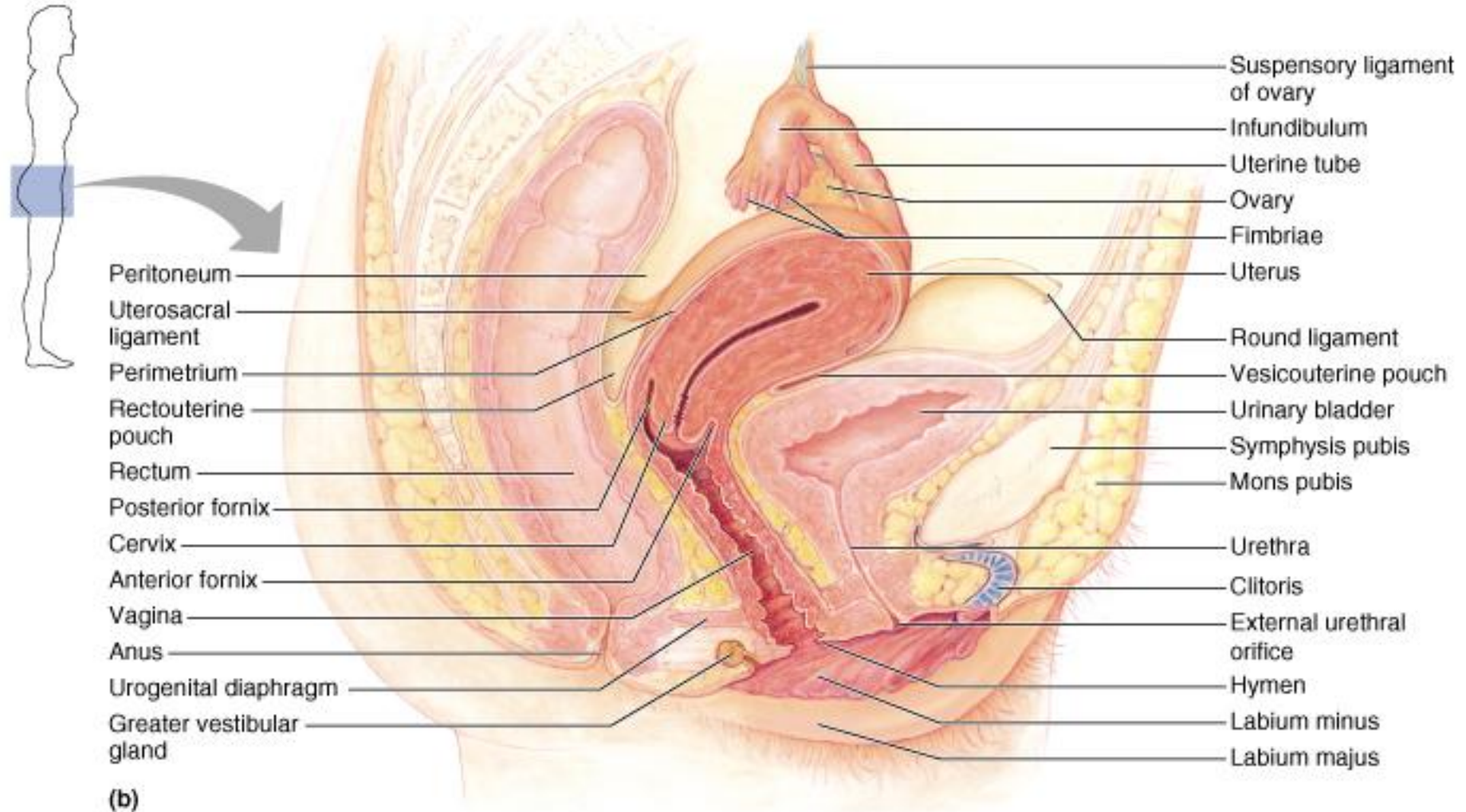

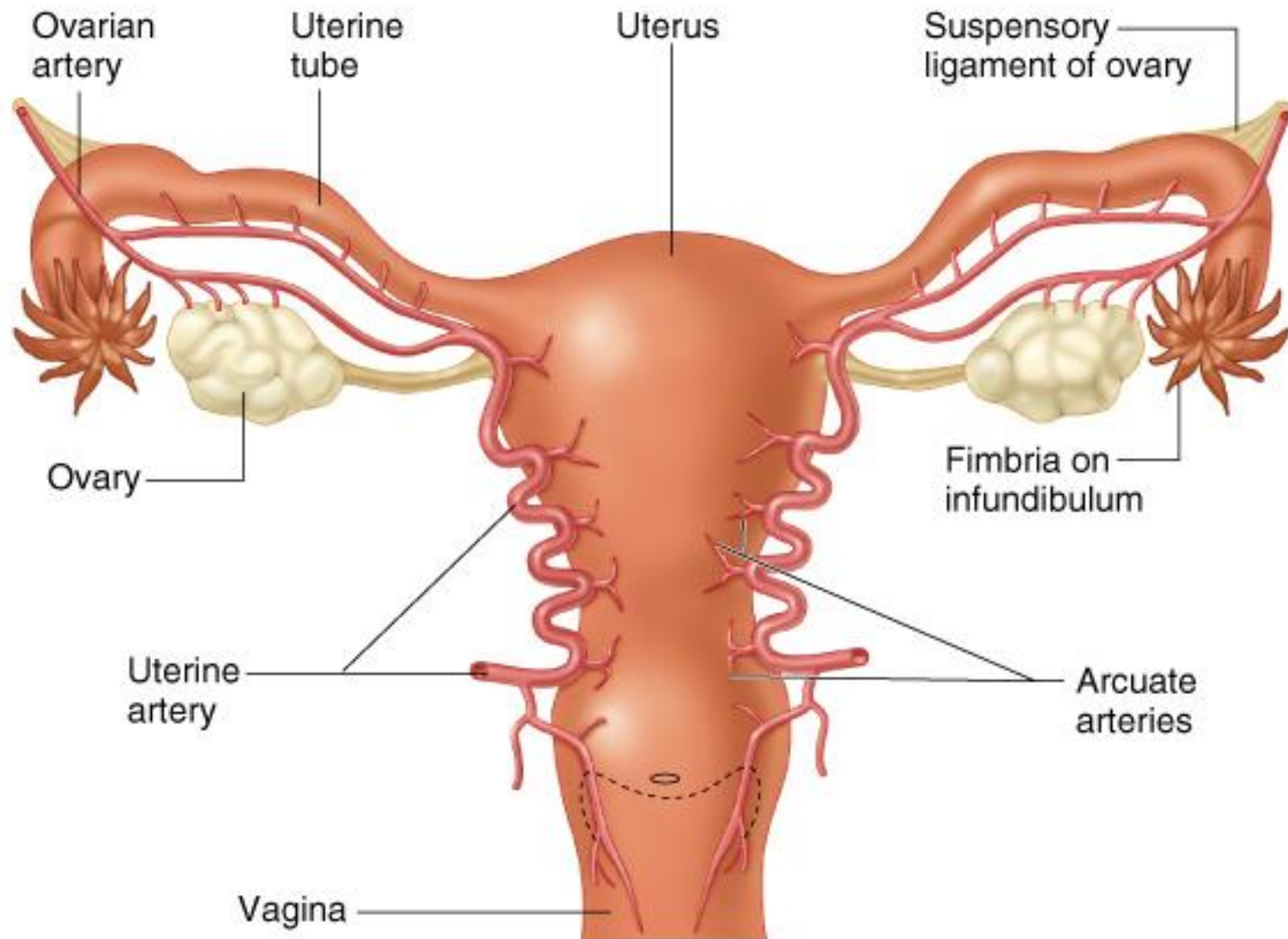

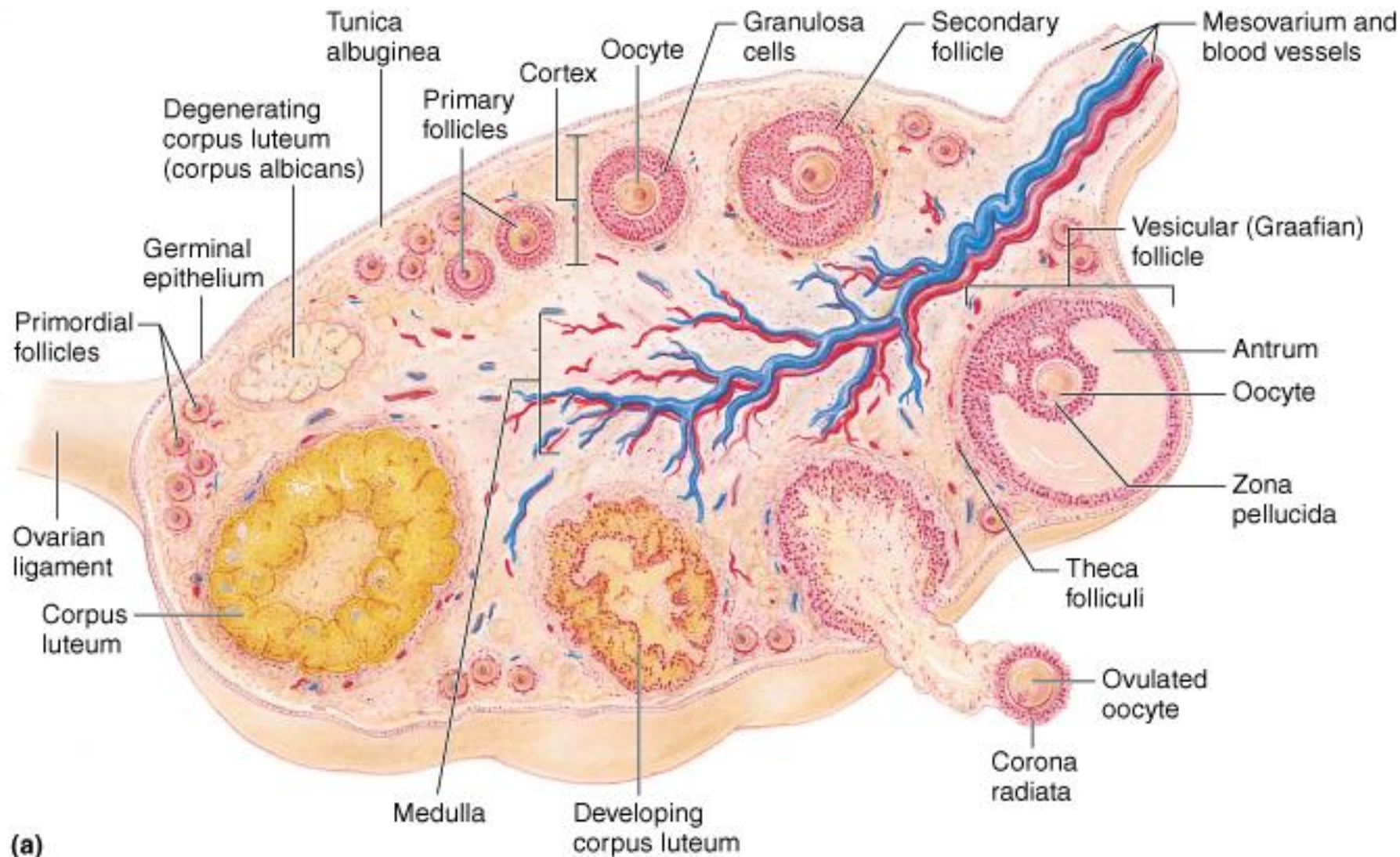

(a)

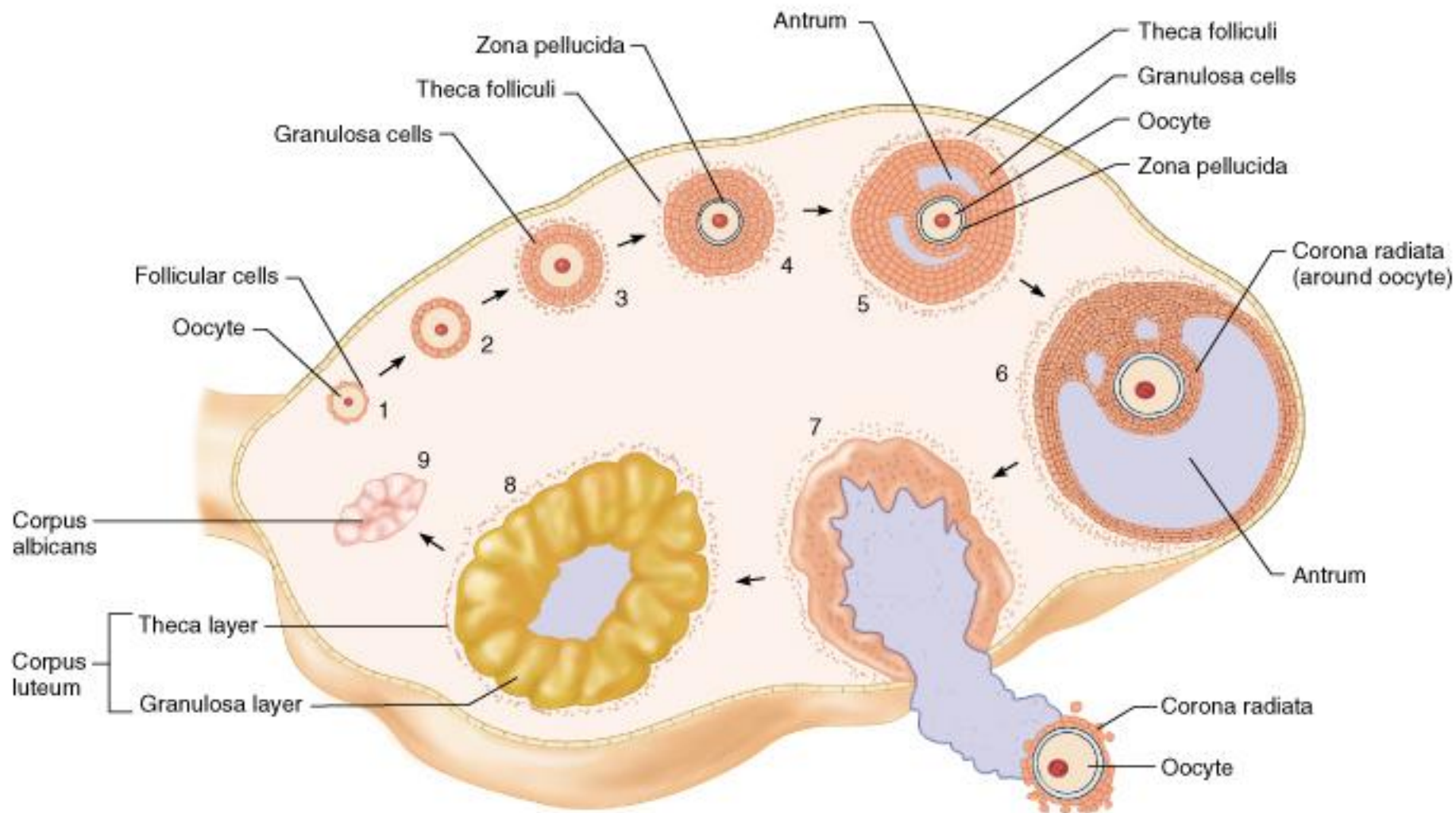

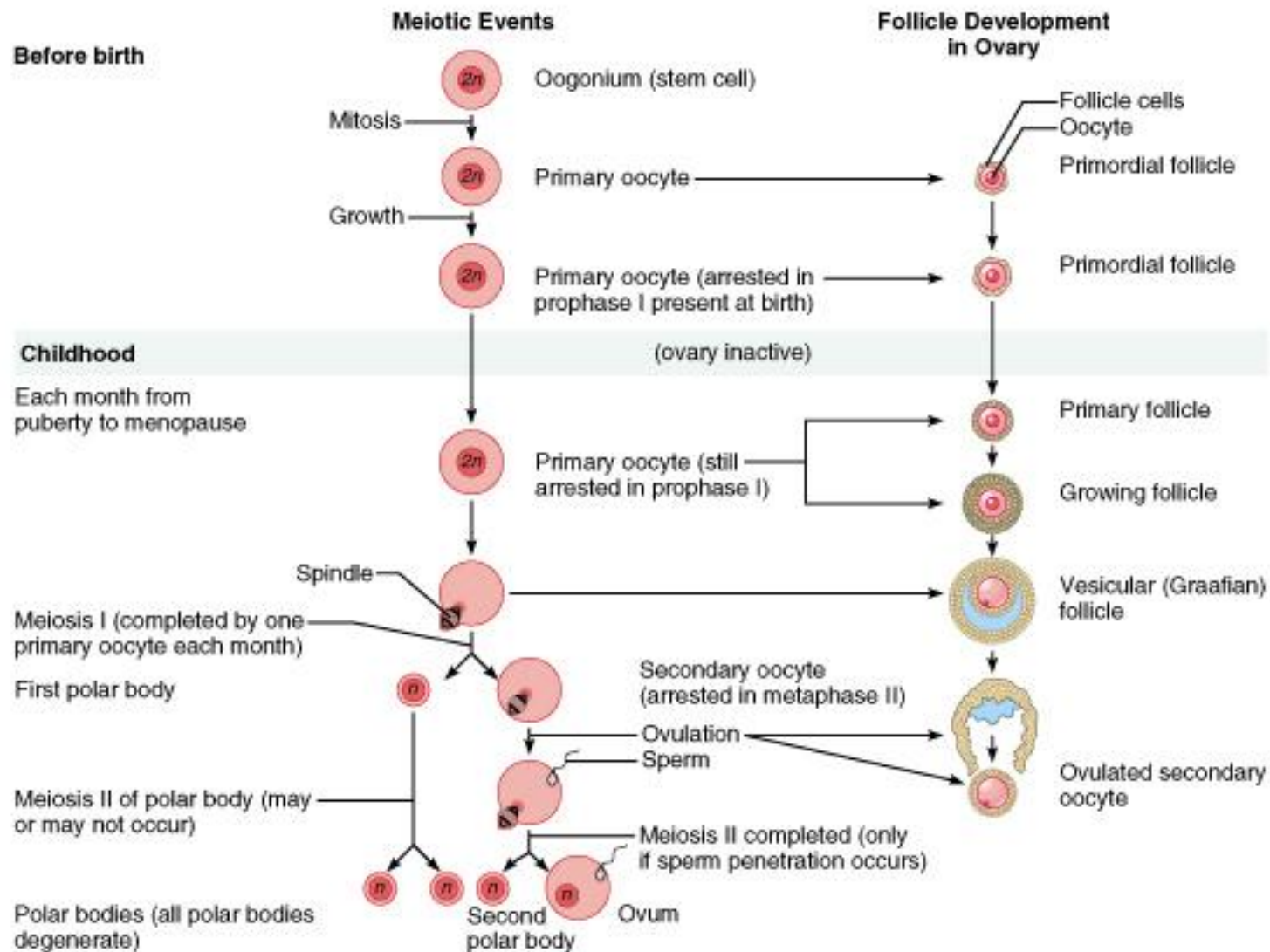

(a) Fluctuation of gonadotropin levels



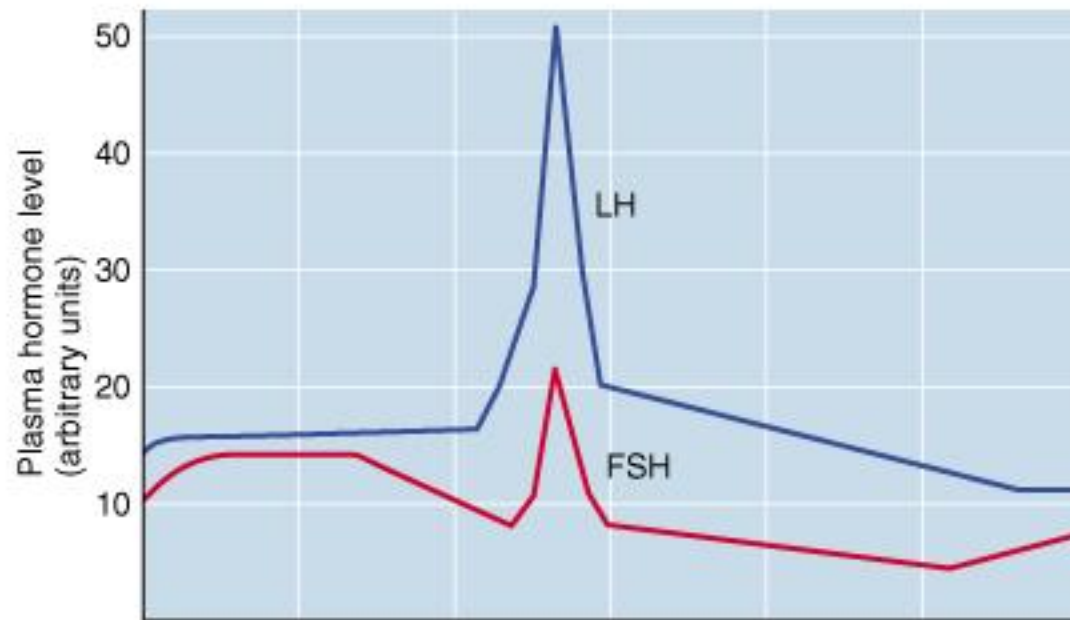

(b) Fluctuation of ovarian hormone levels

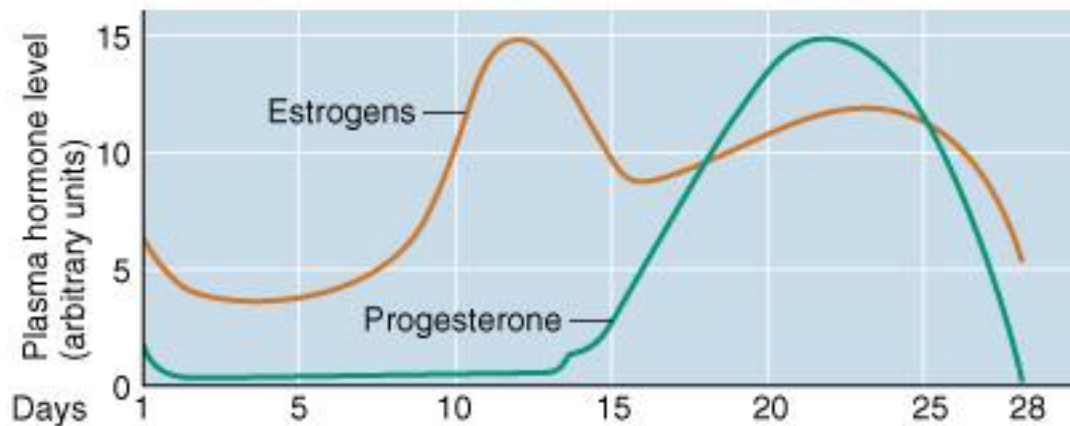

(c) Ovarian cycle



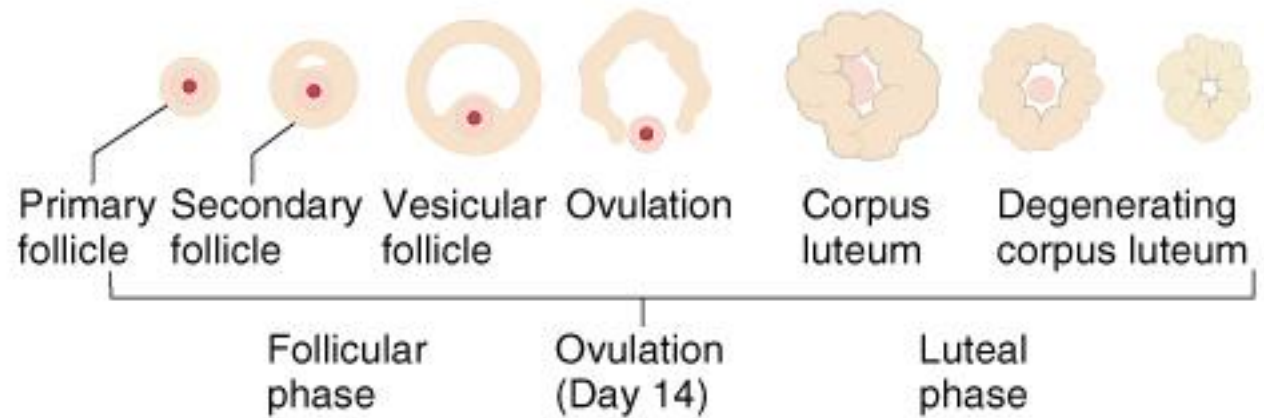

(d) Uterine cycle

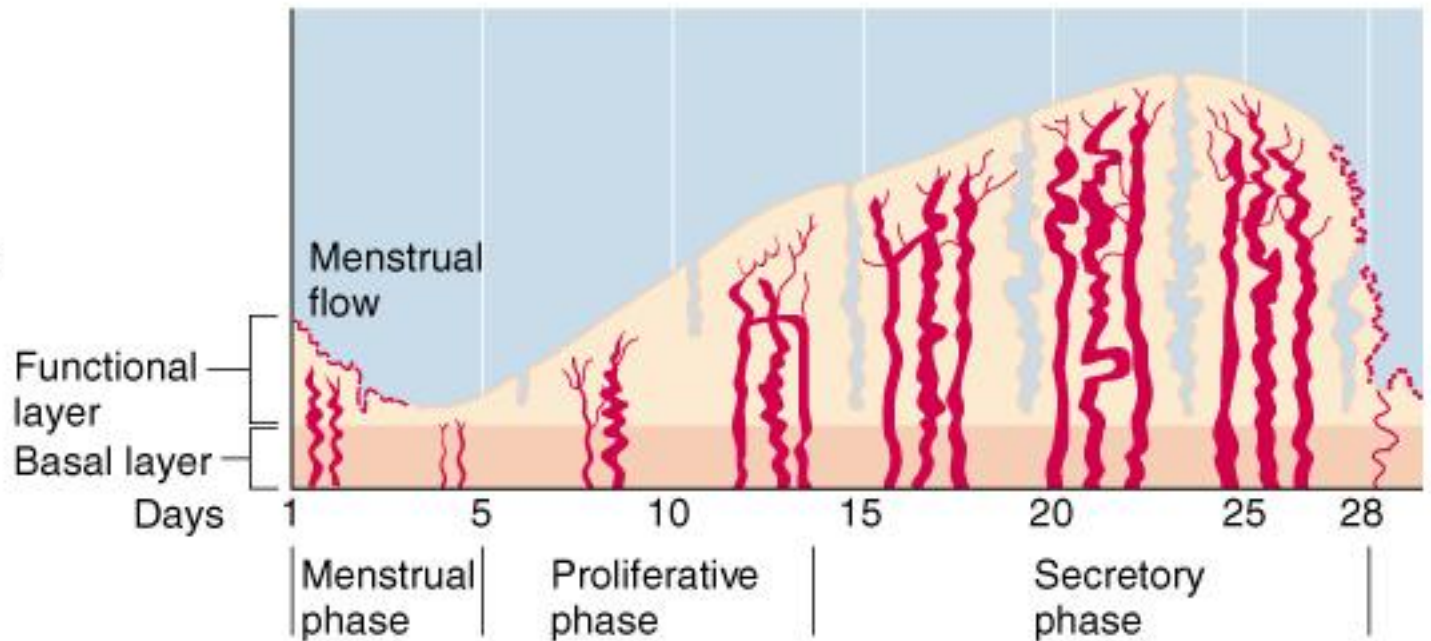

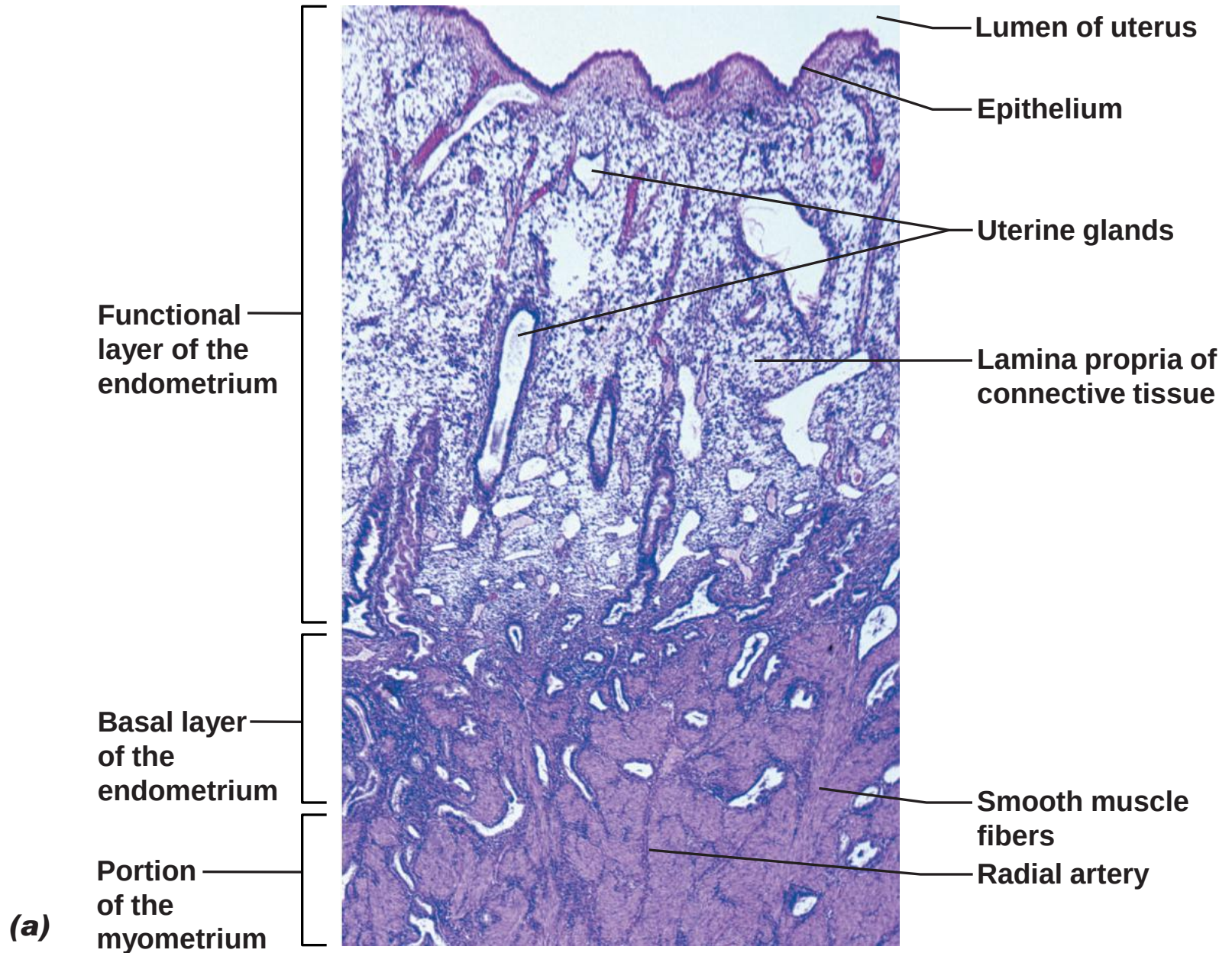

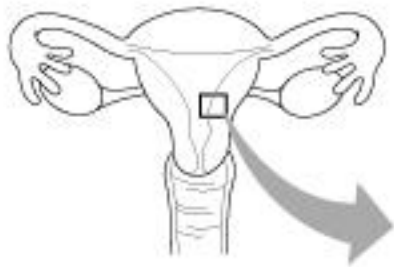

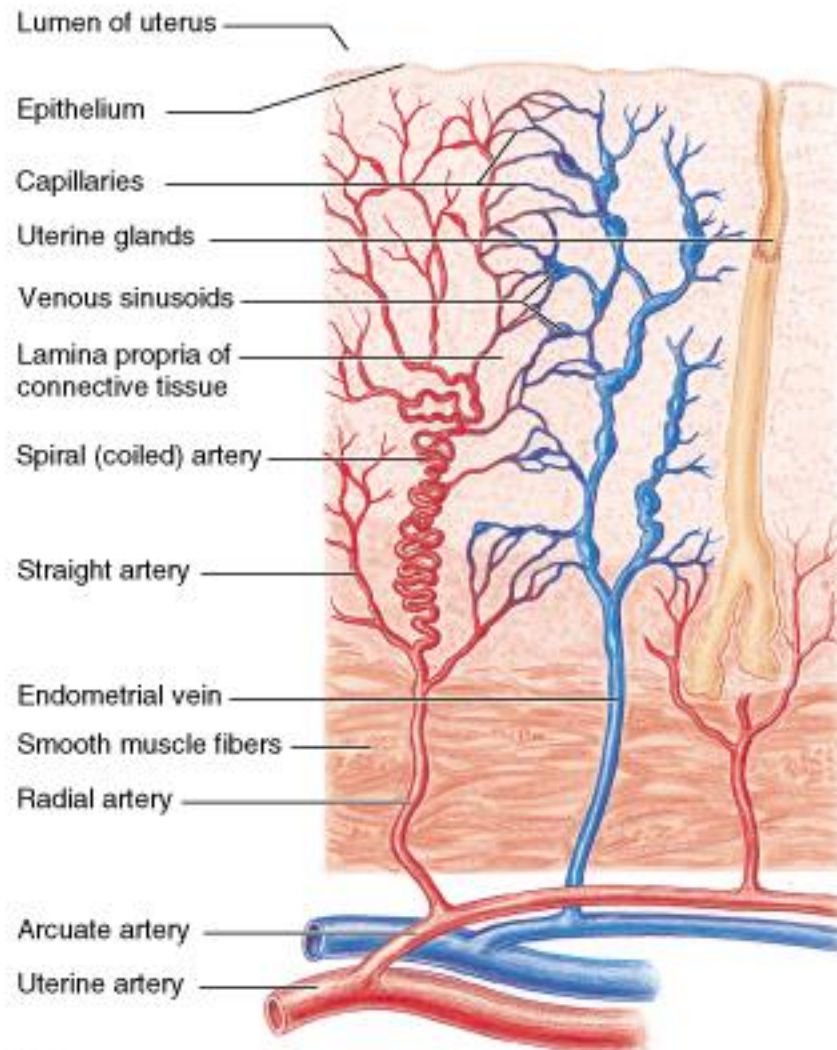

(b)

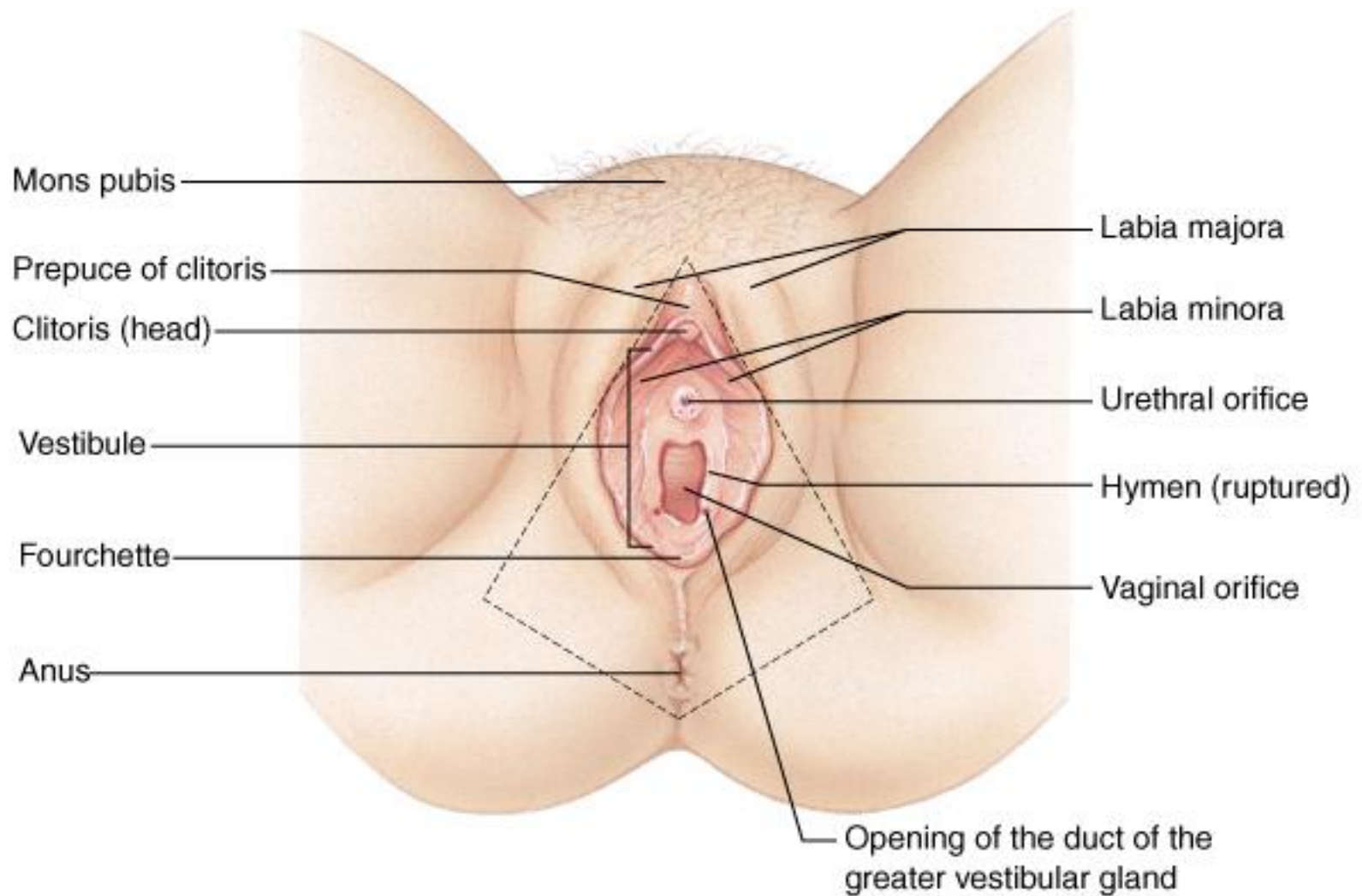

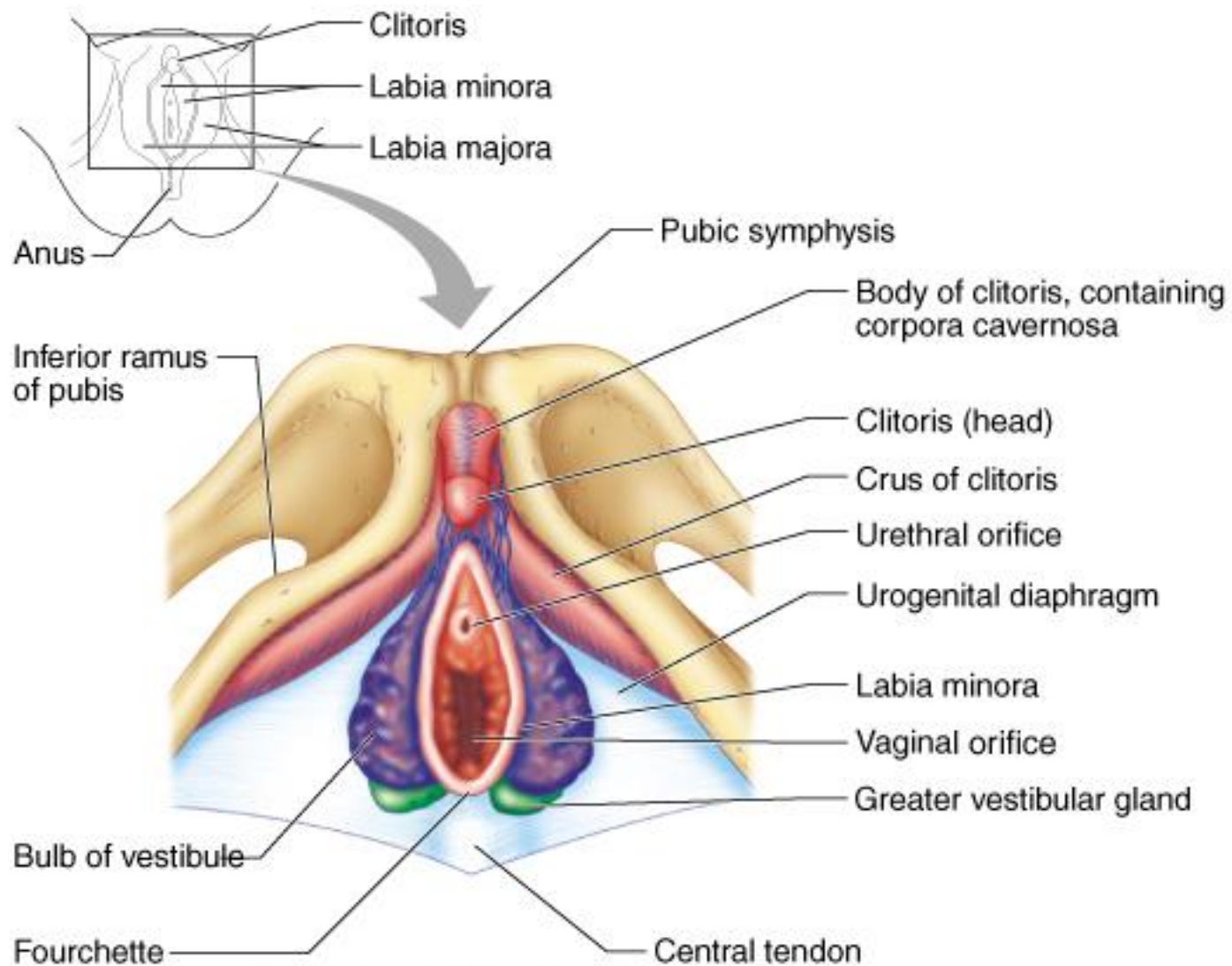

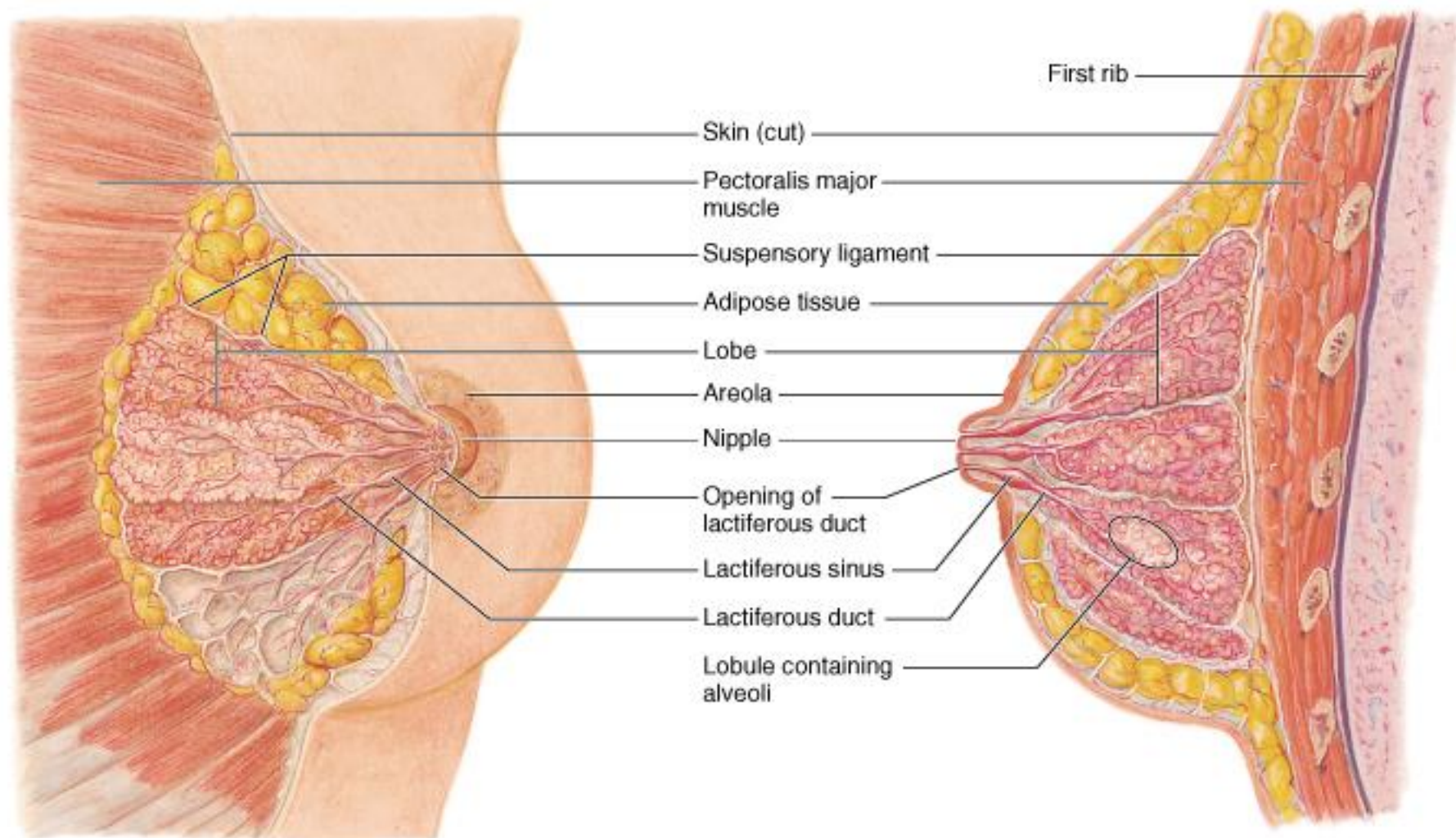

(a)

(b)



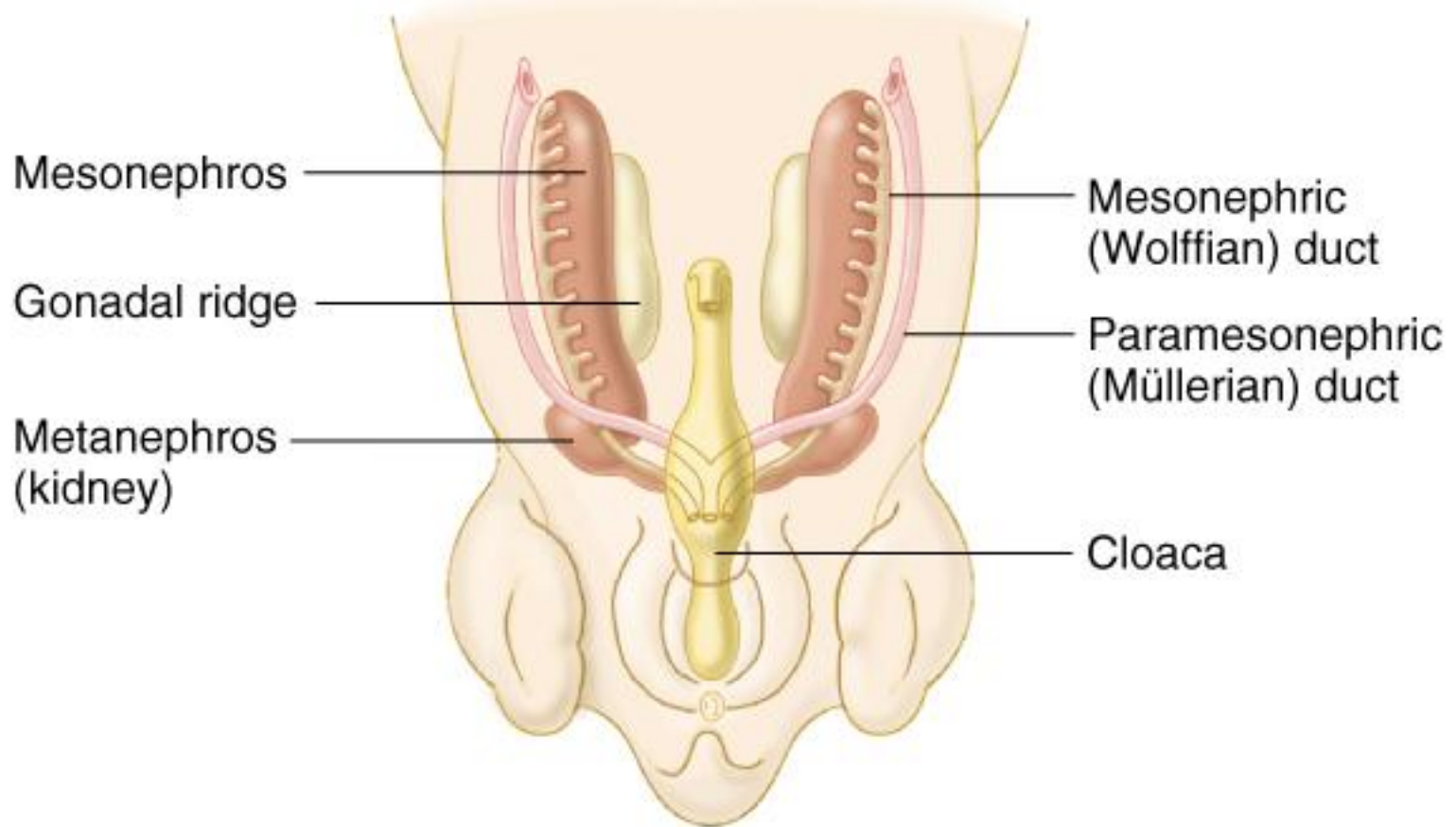

**5–6 week embryo
sexually indifferent stage**



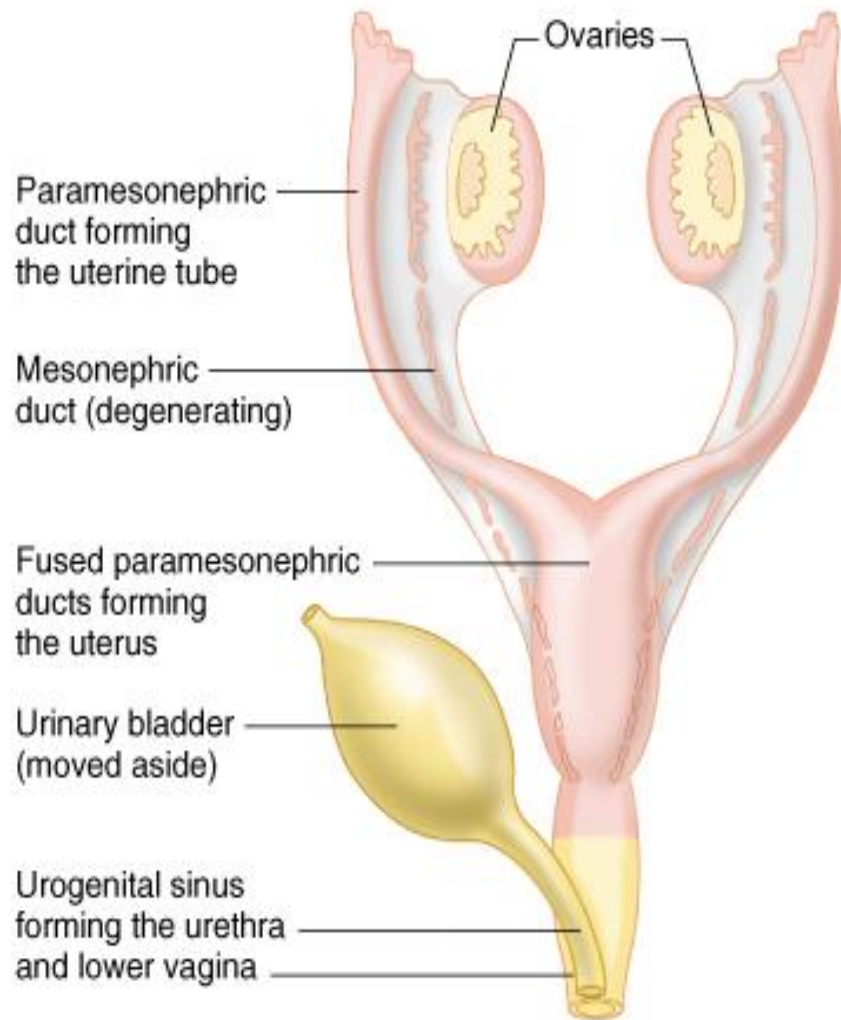

8-9 week female fetus



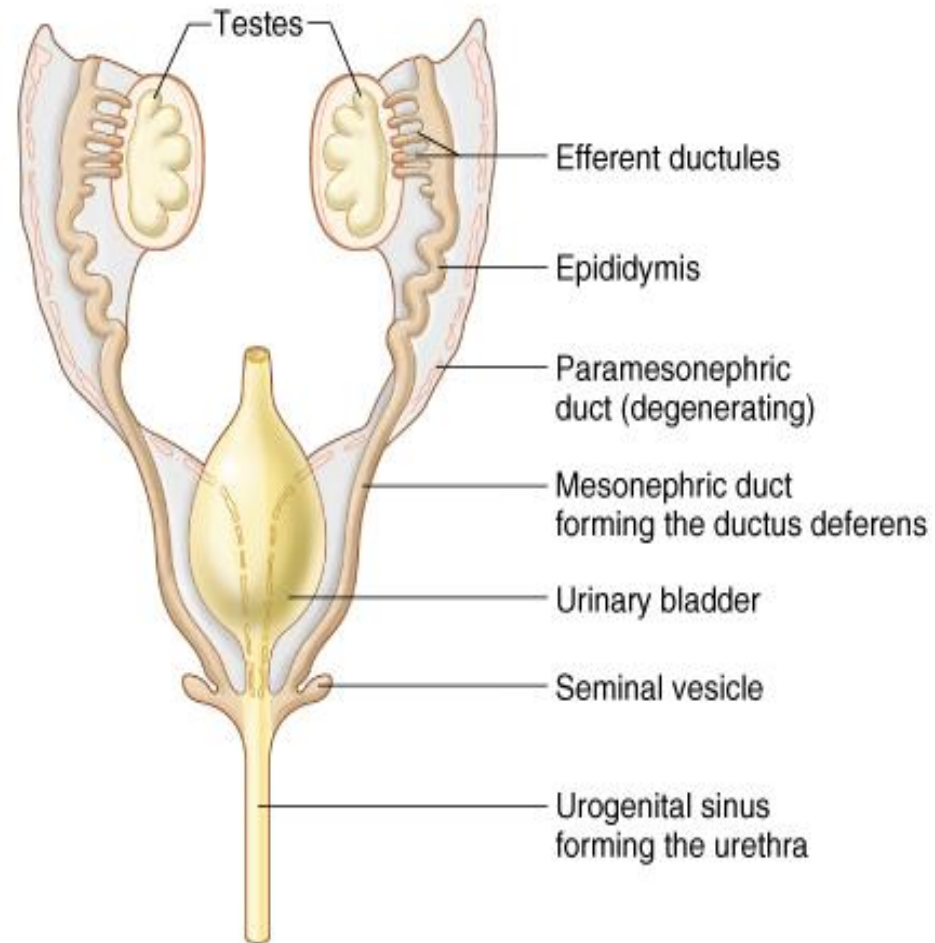

7-8 week male embryo

Copyright © Pearson Education, Inc., publishing as Benjamin Cummings.

Copyright © Pearson Education, Inc., publishing as Benjamin Cummings.



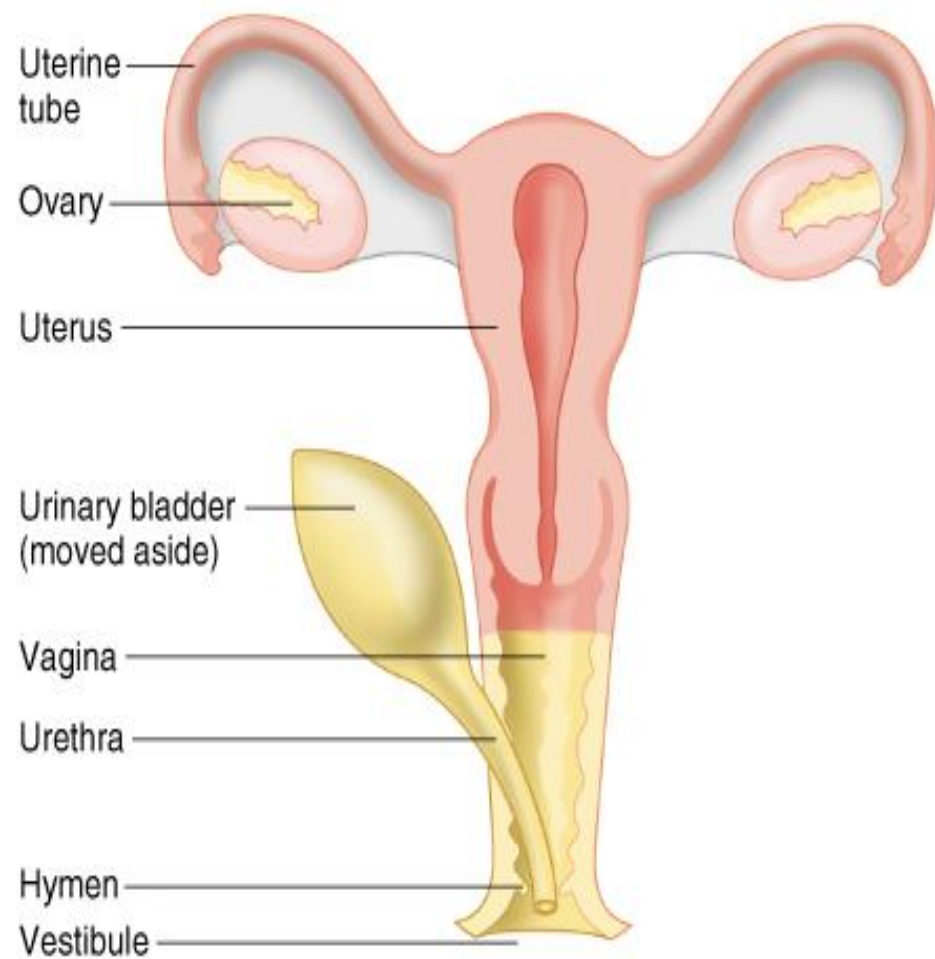

**At birth
female development**



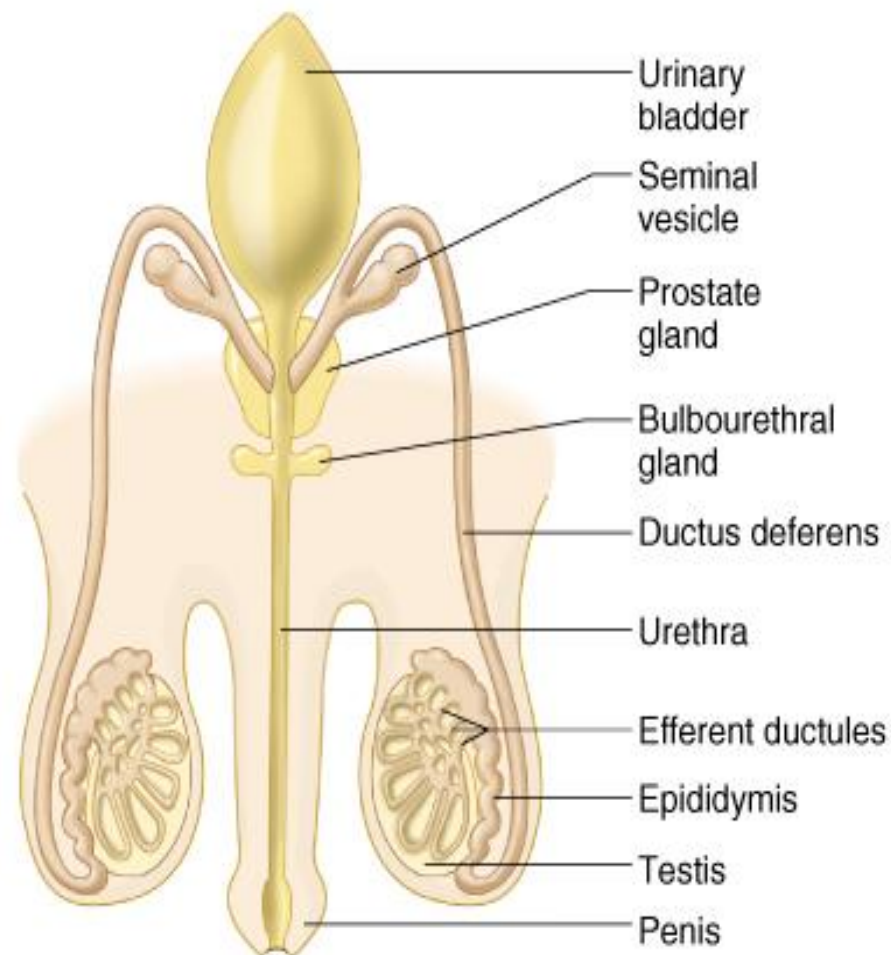

**At birth
male development**